

PREGNANCY & STROKE



DIOGO C. HAUSSEN, MD

Assistant Professor in Neurology, Neurosurgery, and Radiology



**MARCUS STROKE &
NEUROSCIENCE CENTER**



DISCLOSURES:

Stryker Neurovascular / Concentric Medical

- DAWN Trial Site PI
- SELECT Study Site PI
- Consultant

Medtronic / Covidien / ev3 Neurovascular

- STRATIS registry Site PI

Codman / Johnson & Johnson

- Consultant (unpaid)

Vesalio

DIOGO C. HAUSSEN, MD

Assistant Professor in Neurology, Neurosurgery, and Radiology



**MARCUS STROKE &
NEUROSCIENCE CENTER**



“STROKE”



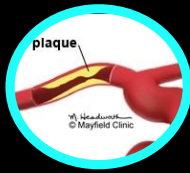

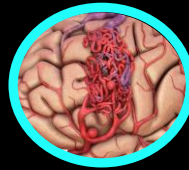

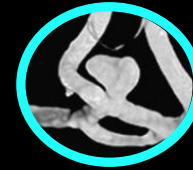

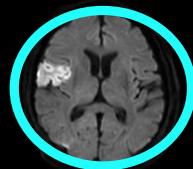

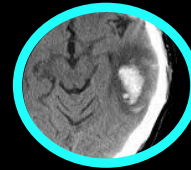

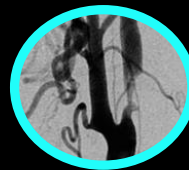

STROKE AND PREGNANCY

- US: incidence of stroke in pregnancy is increasing.
 - Nationwide Inpatient Sample
 - Between 1994–1995 to 2006–2007,
 - Rates of antenatal and postpartum hospitalizations for stroke increased by 47% and 83%, respectively.

Kuklina et al. 2011

- Rate of stroke: 25–34 cases per 100,000 deliveries
- While stroke in non-pregnant woman aged 15–44 years of age is 11 per 100,000 women
- Small percentage of pregnant women are diagnosed with stroke, BUT accounts for 12% of maternal deaths and contributes to significant fetal morbidity and mortality.

Aneurysm

- **Definition:**
 - Acquired lesions of the major arteries.
 - Commonly at branching points
- **Mechanism:**
 - Hemodynamic stress
 - Inflammation
 - Genetic predisposition
- **Prevalence:**
 - 3.2% in adults
- **Age:**
 - Peak 60-79yo



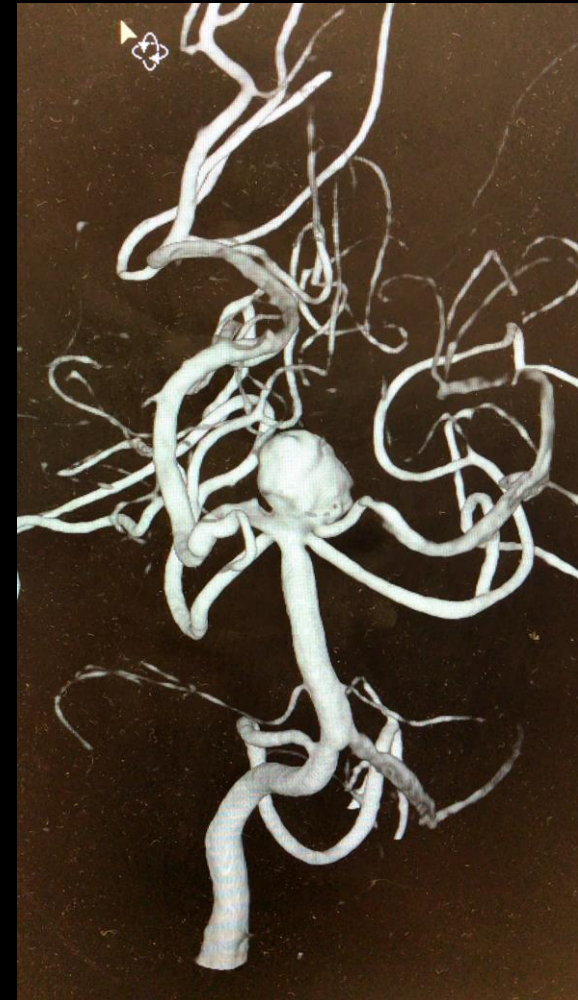

Hashimoto et al. Neur Res 2006;28
Theodotou CB. Asian J Neuros 2017; 12
Krings et al. Neuroradiology 2004;47
Vlak M. Lancet Neurology 2011;10
Rinkel G. Stroke 1998; 29

Microscopy

- **Histopathology:**
 - Intracranial arteries: No Elastica Externa
 - Discontinuation of media and internal elastica
 - More frequently acellular

Kondo et al. Stroke. 1997;28

Harrigan M, Deveikis J. 2nd Edition. Springer. 2013



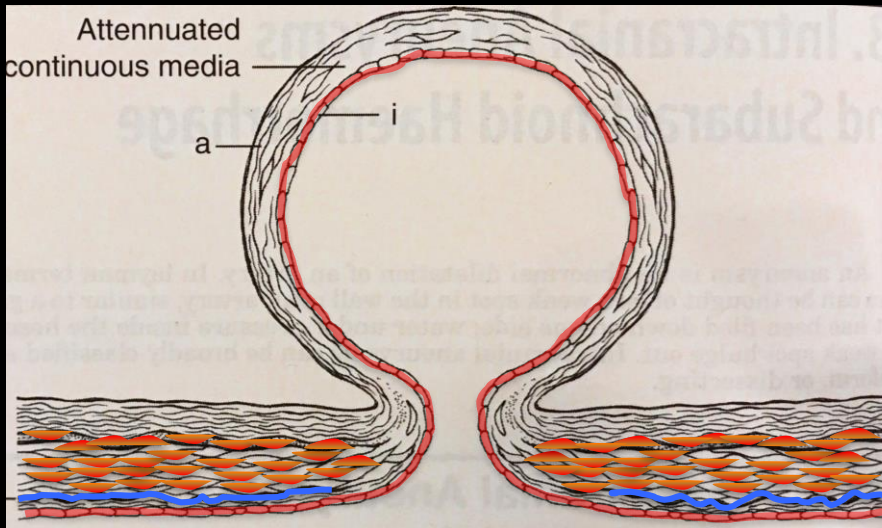

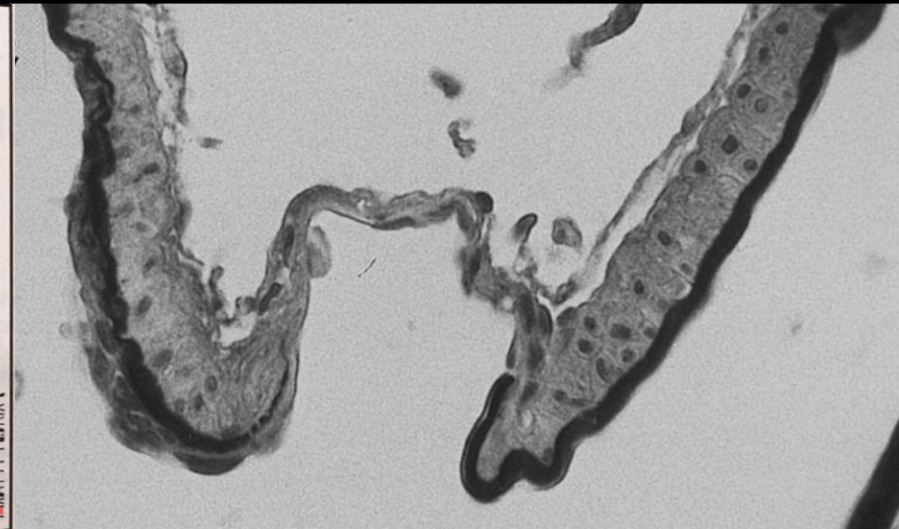

Why Are We Discussing Aneurysms?



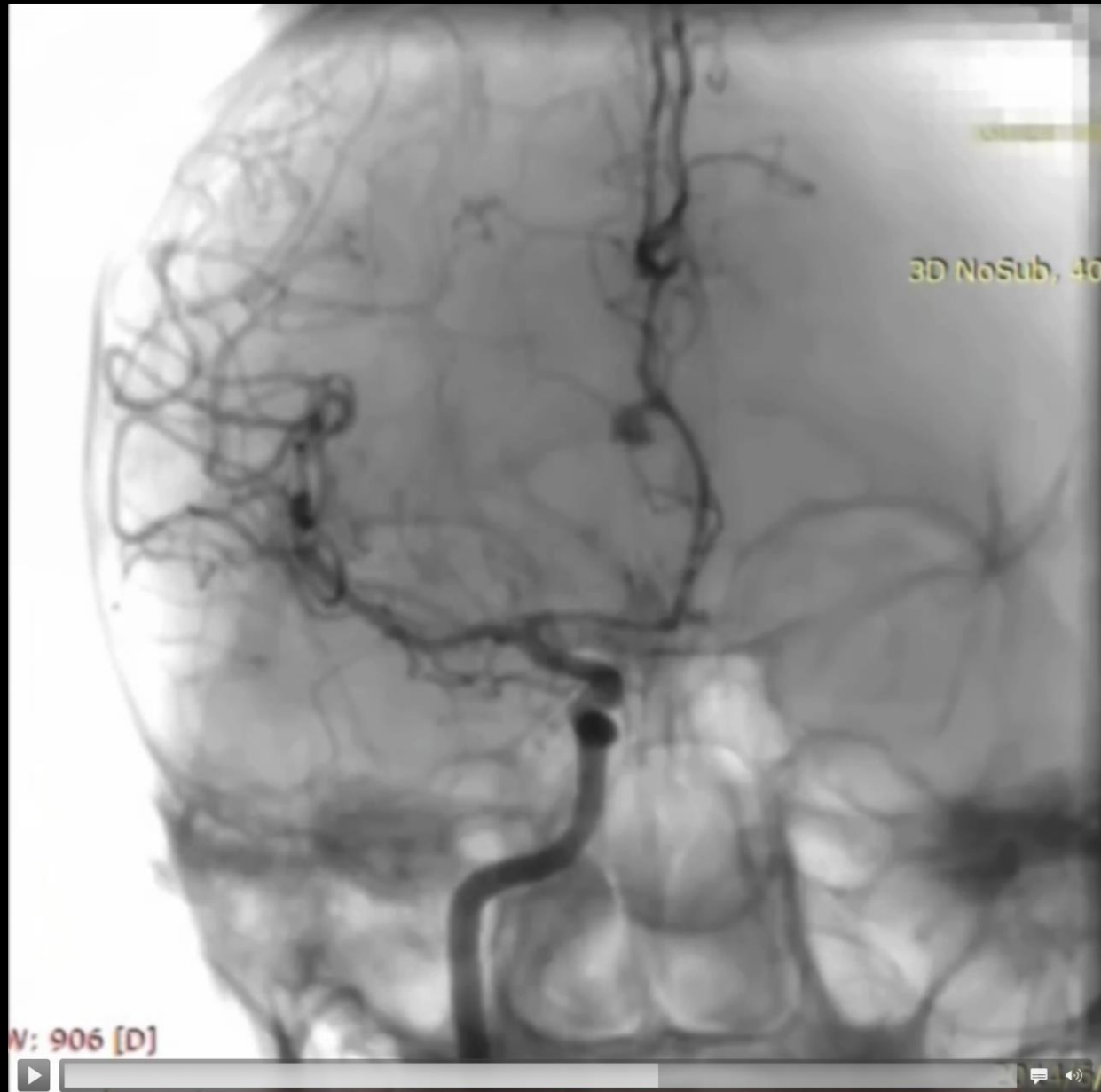

Why Are We Discussing Aneurysms?

Aneurysms

PREGNANCY

- Plasma volume
 - Increases by 50%
 - Plateau at 30-34w

POSTPARTUM

- Body prepared for event (birth) that requires rapid coagulation
- Coagulation activated / fibrinogen increased
- Coagulation inhibitors decreased

Aneurysms During Pregnancy

- SAH: pregnant 5x of nonpregnant (of same age).
- 0.01-0.05% of all pregnancies
- Risk of rupture increases as gestation progresses (peak 30-34w)
- Valid to treat the aneurysm prior to pregnancy

Aneurysm Treatment: Surgery

Advantages:

Duration

Hematoma Evacuation

Disadvantages:

Invasive

Retraction Injury

Perforating vessels

Seizures



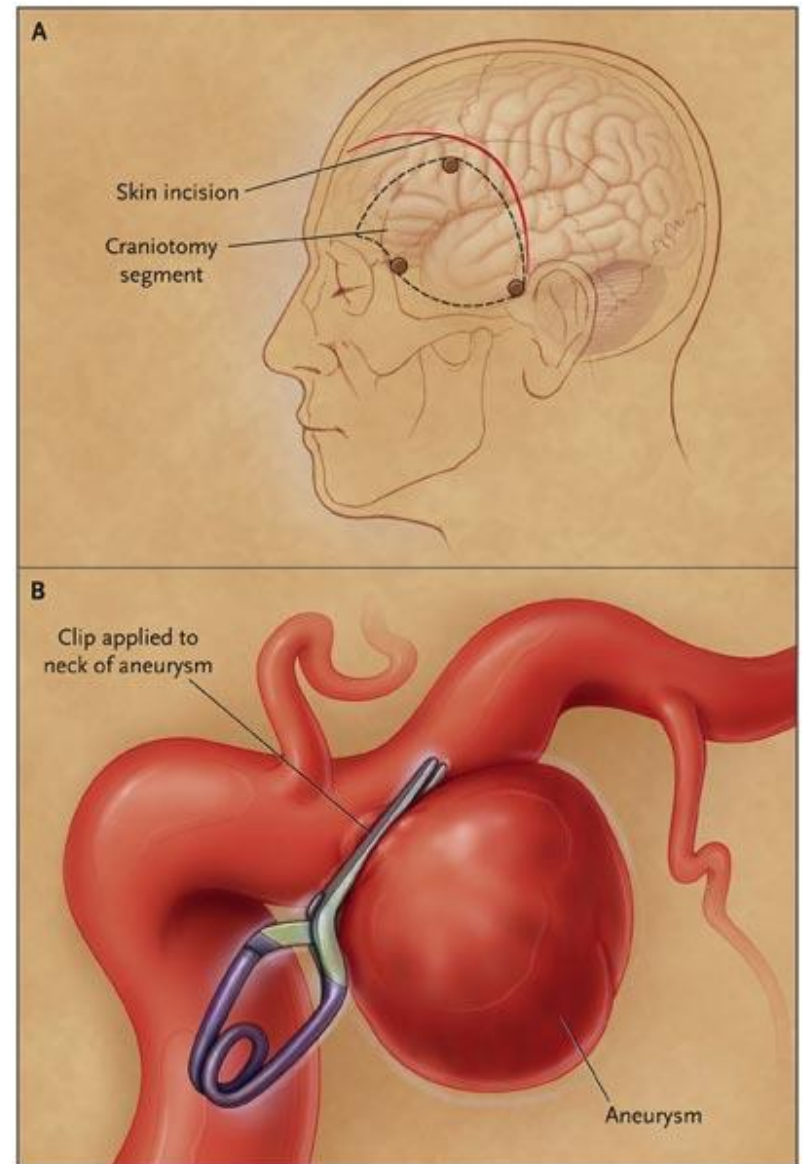

Aneurysm Treatment: Endovascular Coiling

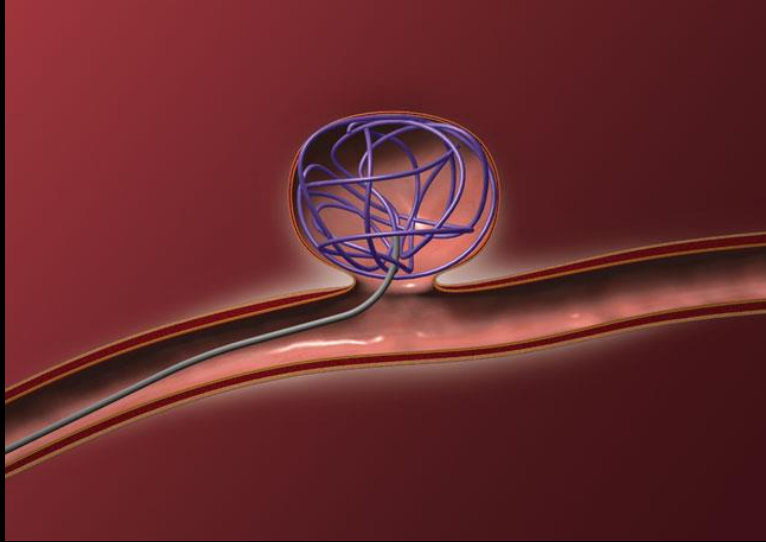

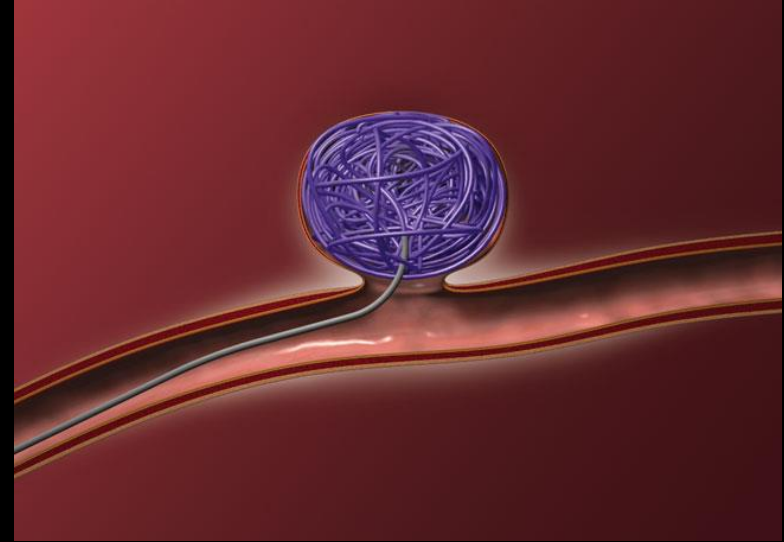

Advantages:

Less invasive

Disadvantages:

Coil compaction with need for retreatment



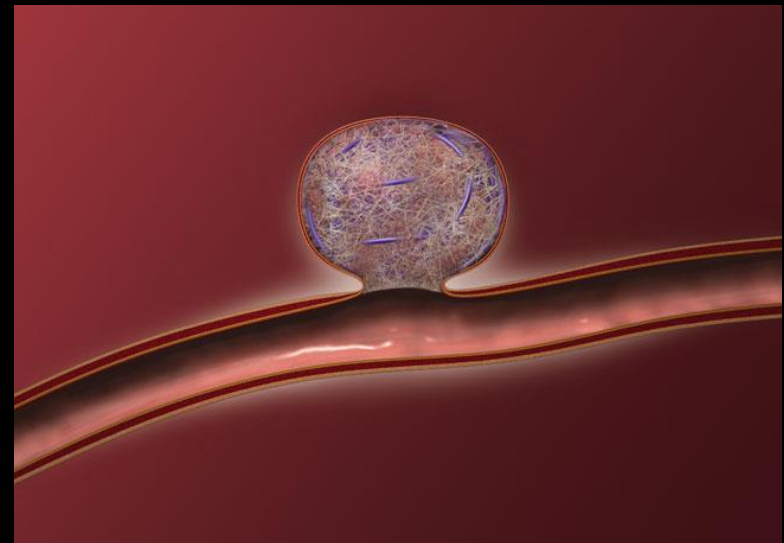

Wide-Necked Aneurysms



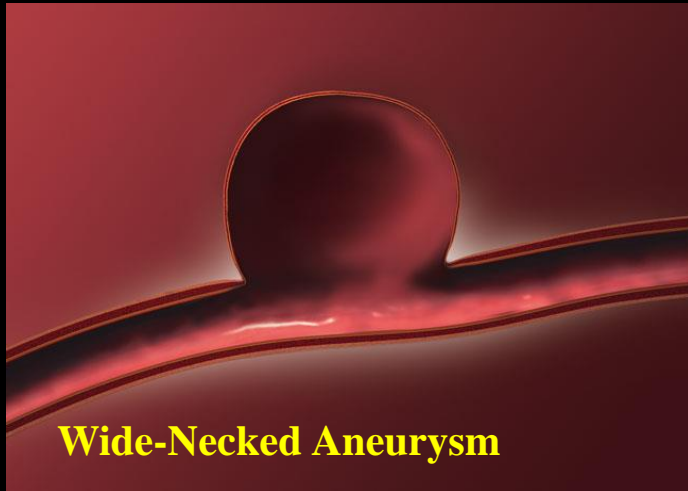

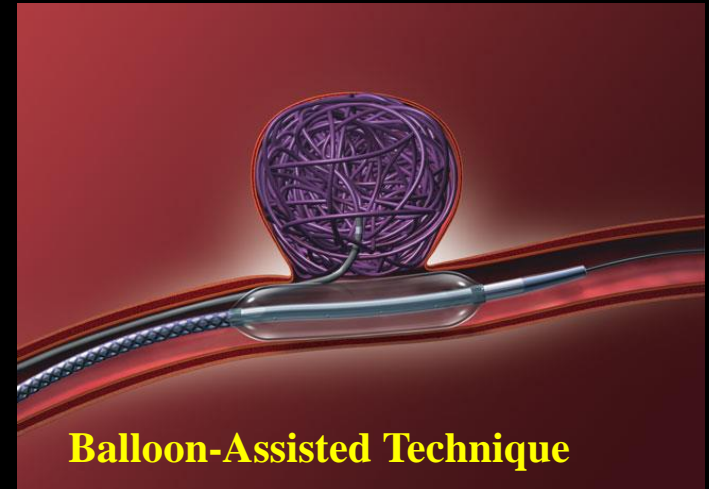

Wide-Necked Aneurysm:

- Neck > 4 mm
- Dome: Neck Ratio $< 2:1$

Balloon Remodeling



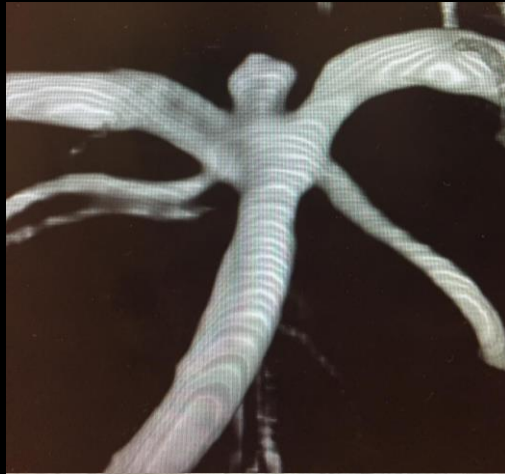

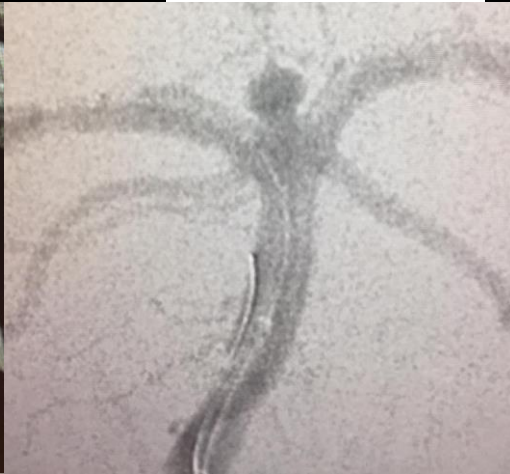

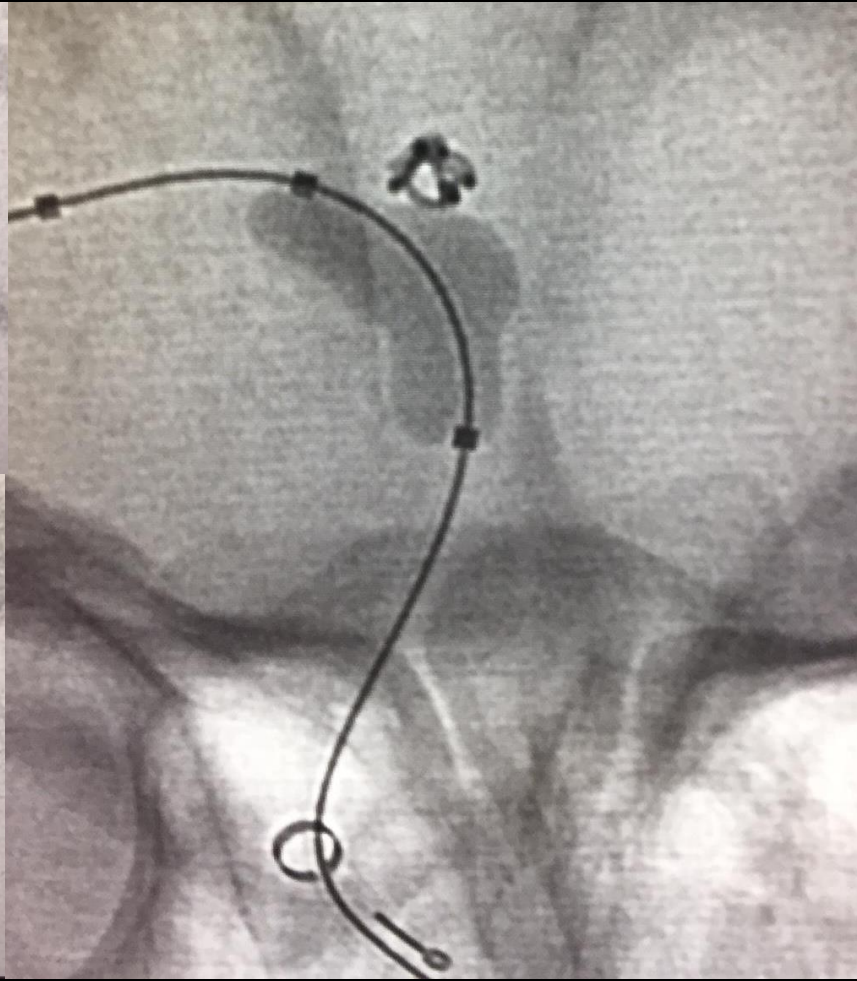

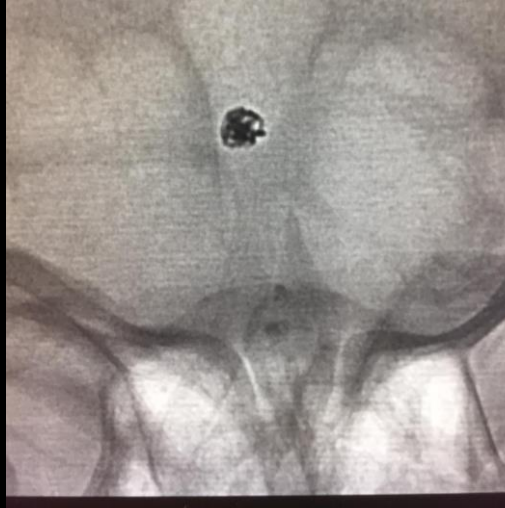

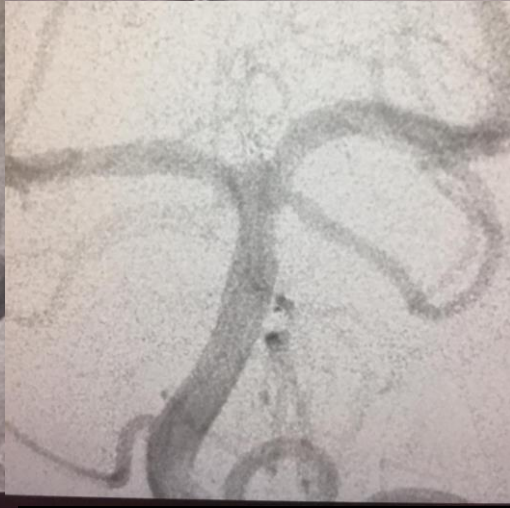

Wide-Necked Aneurysms

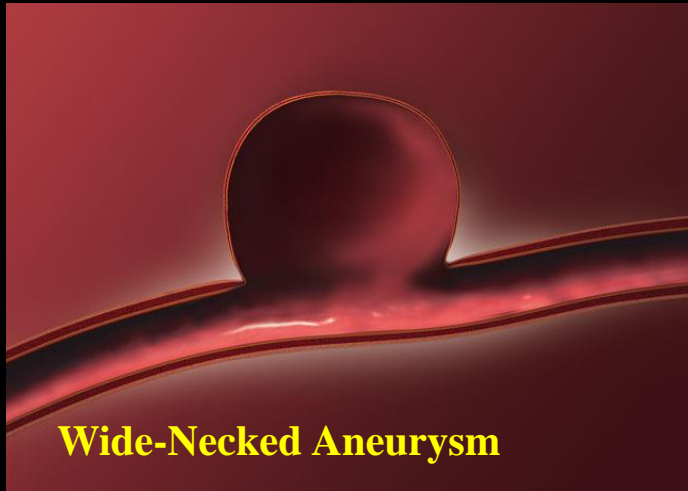

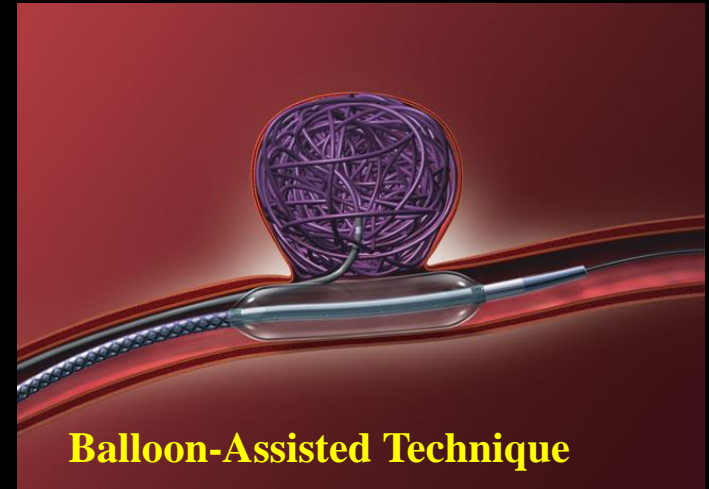

Wide-Necked Aneurysm:

- Neck > 4 mm
- Dome: Neck Ratio $< 2:1$



NEW TECHNOLOGIES



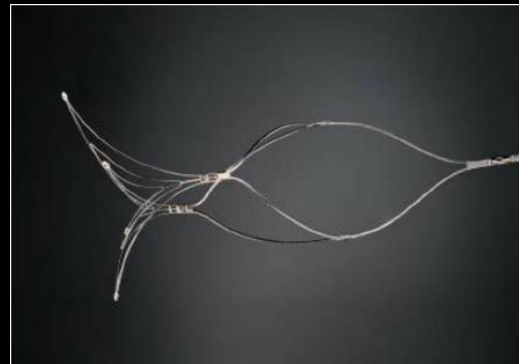

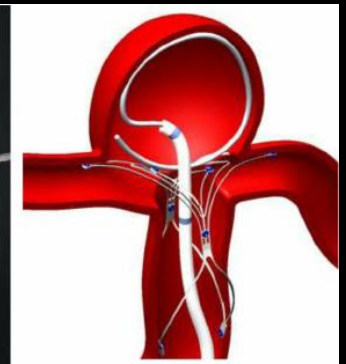

The WEB™ Aneurysm Embolization Device



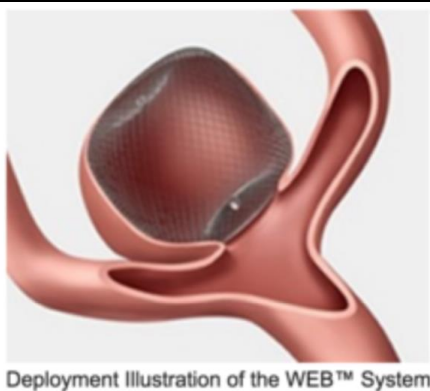

Deployment Illustration of the WEB™ System



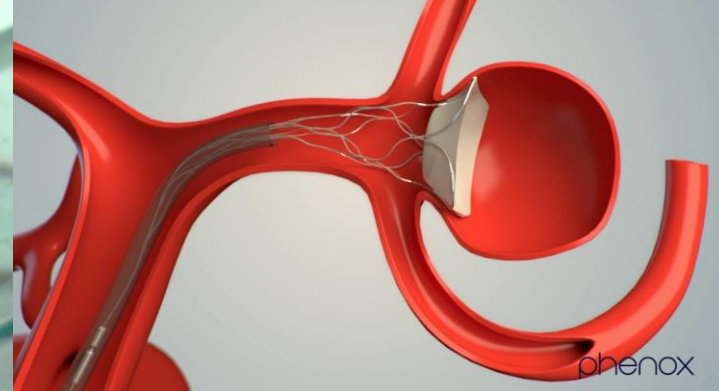

phenox

FLOW DIVERGING STENTS

Surpass Streamline



SILK stent

p64 Flow Modulation Device

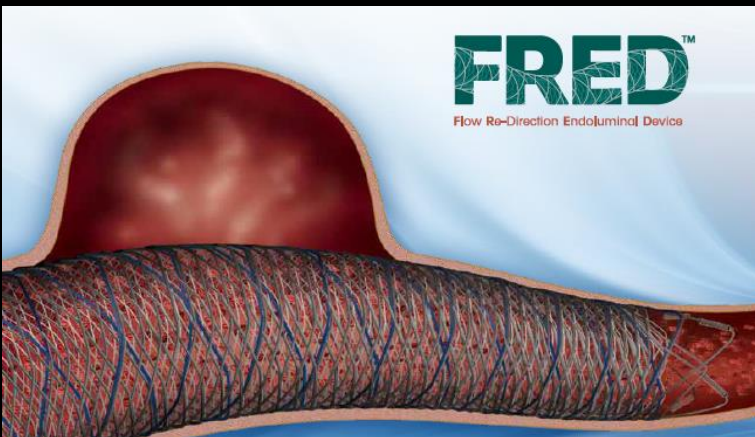

How does the PED Work?

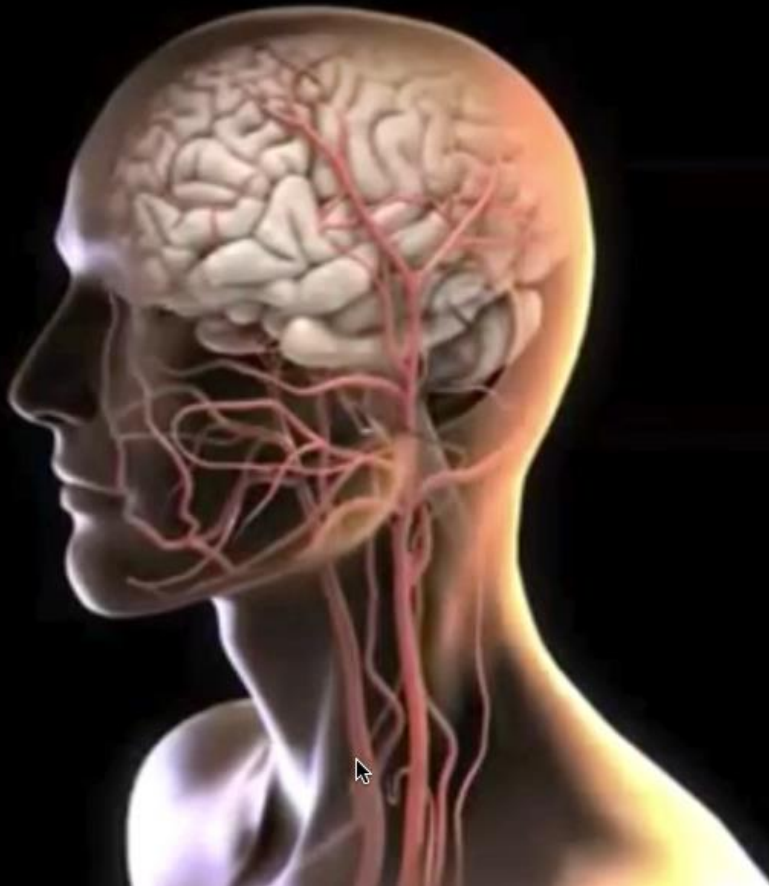

Case Example – Pre Treatment







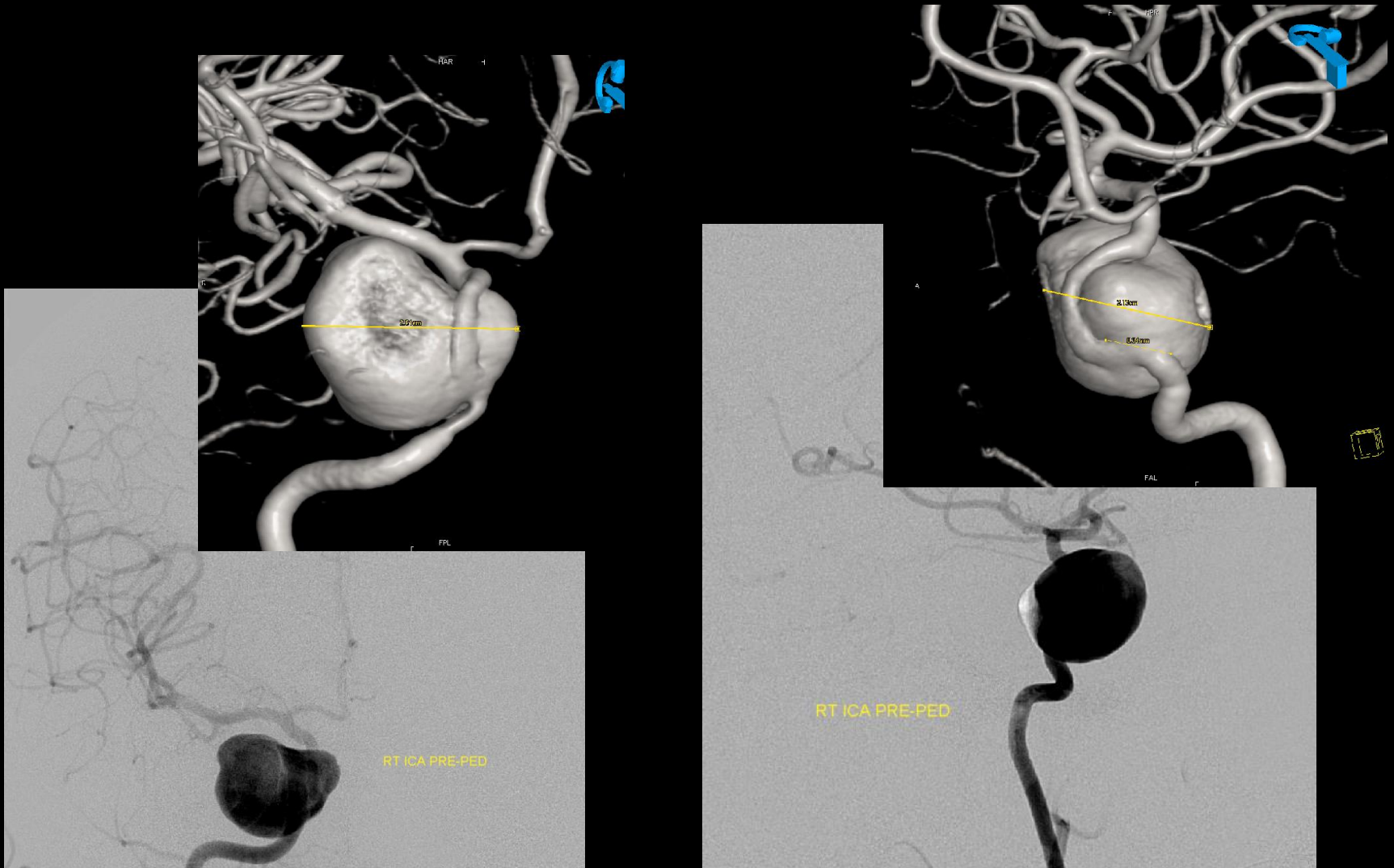

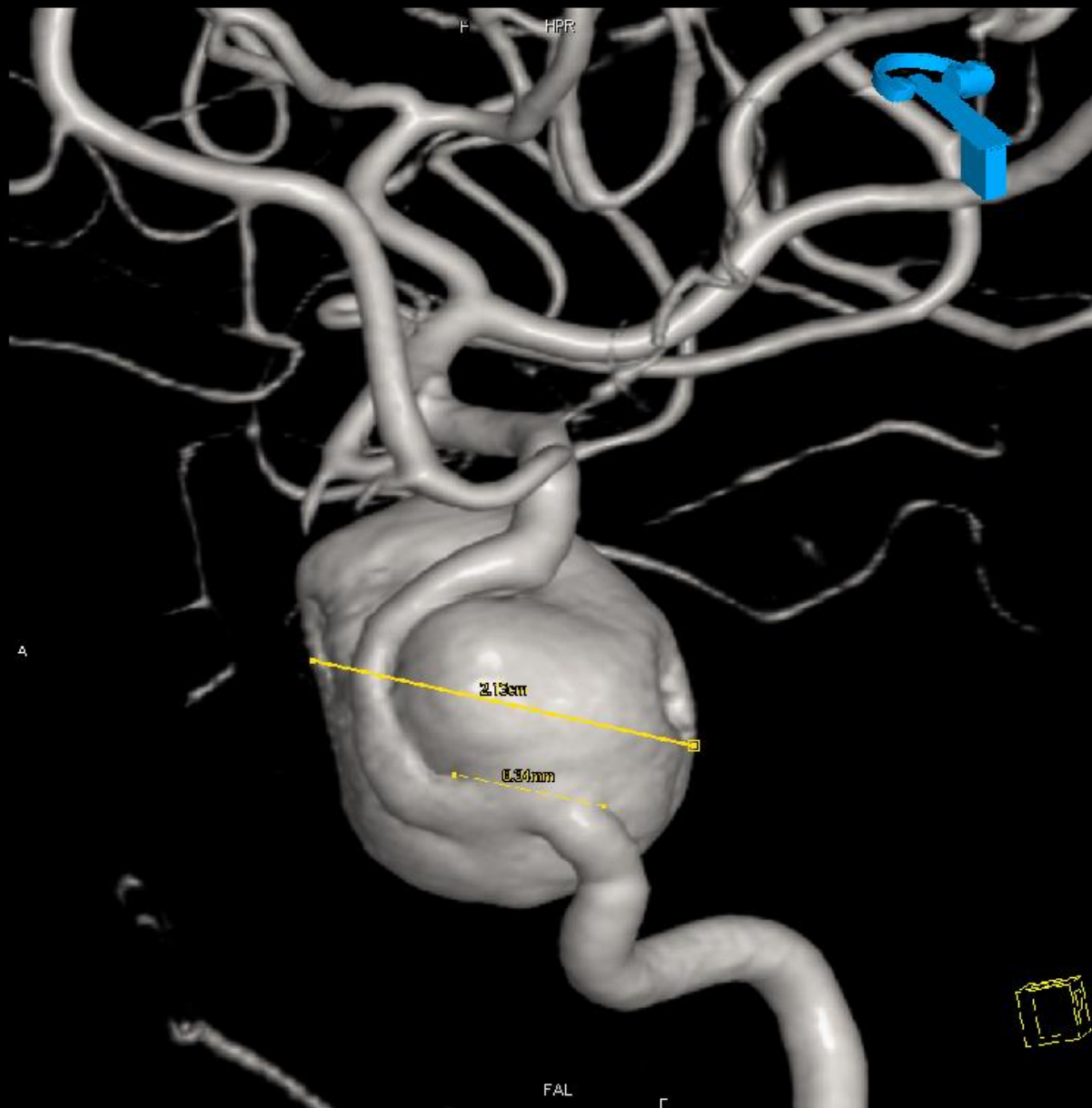

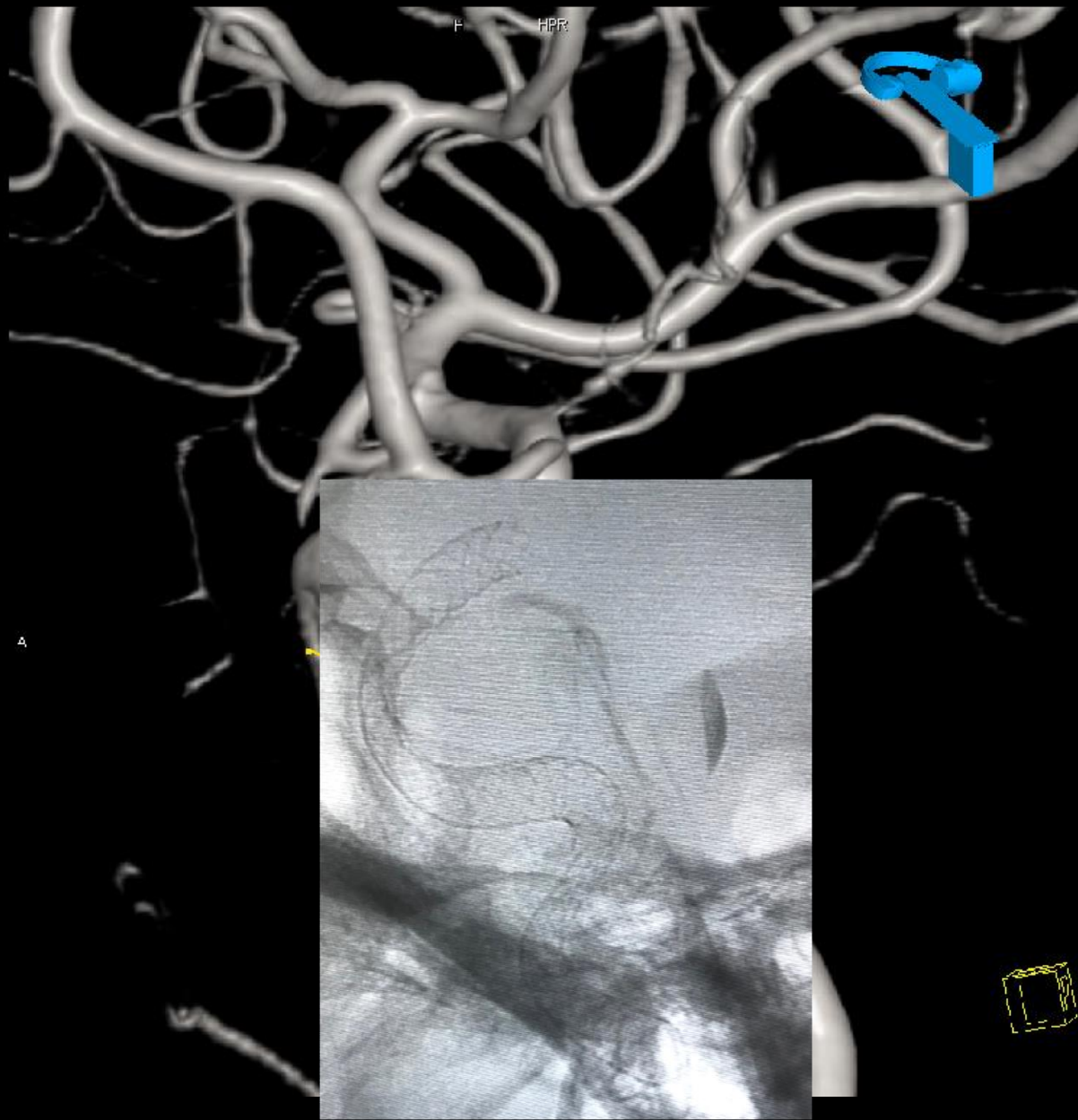

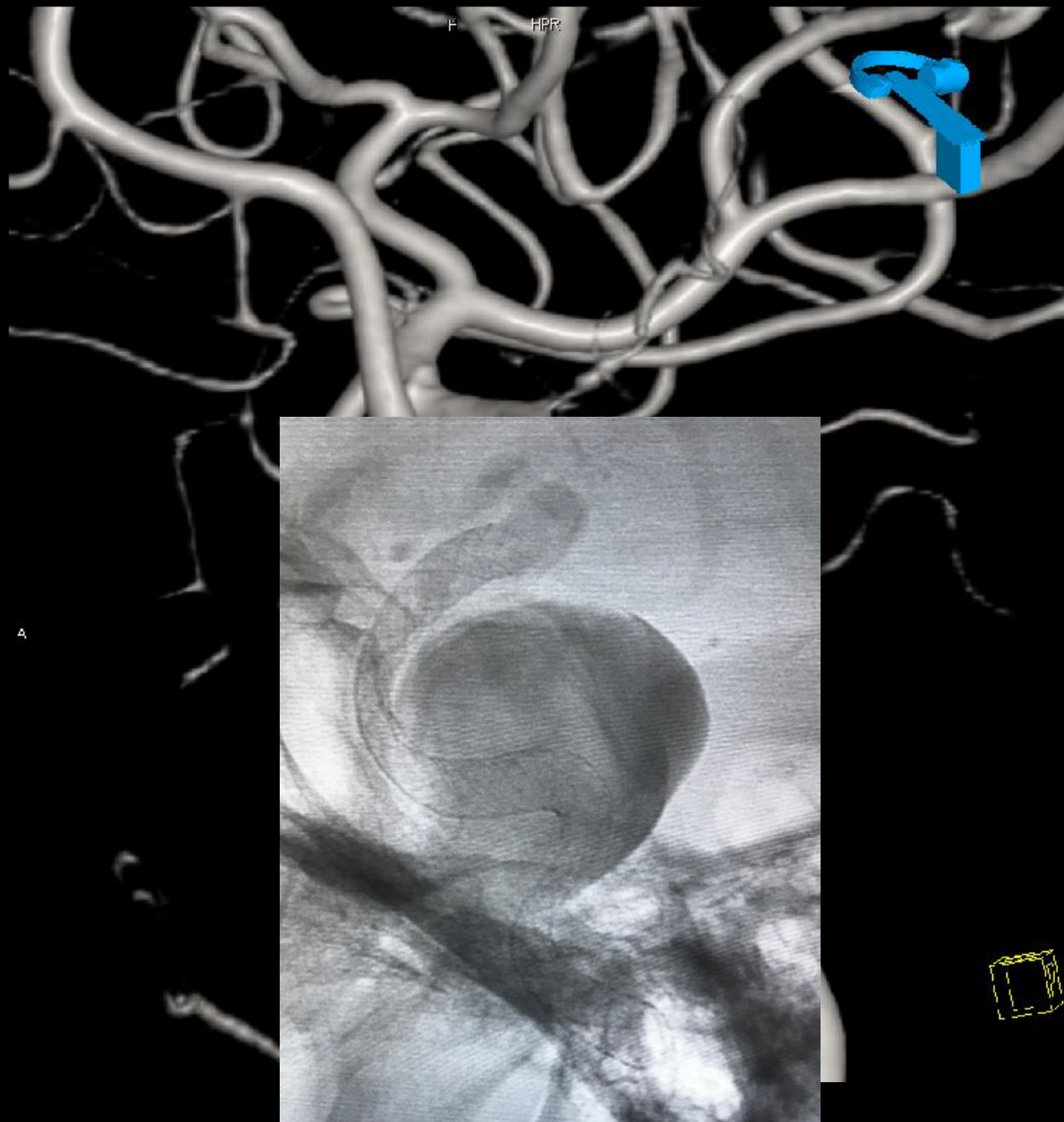

Case Example – Follow-Up



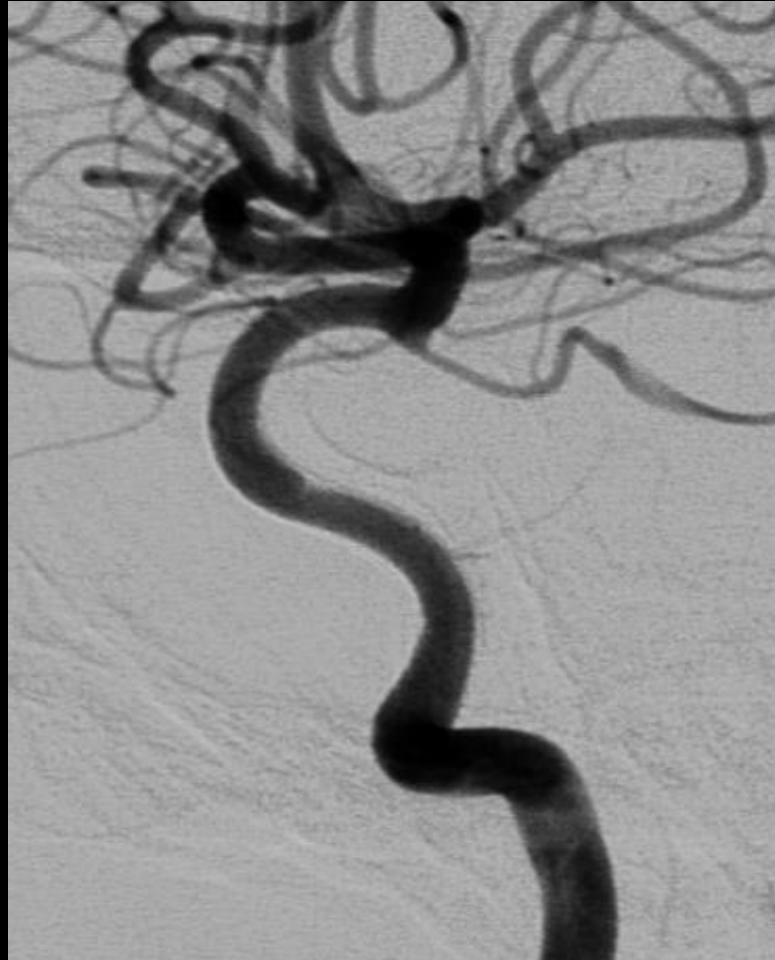

ARTERIOVENOUS MALFORMATION

- Congenital vascular lesion
- Direct connection between arteries and veins without intervening capillary bed
- 0.005-0.6% of population
- Men 55%
- Presentation:
 - Hemorrhage
 - Seizures
 - Headaches



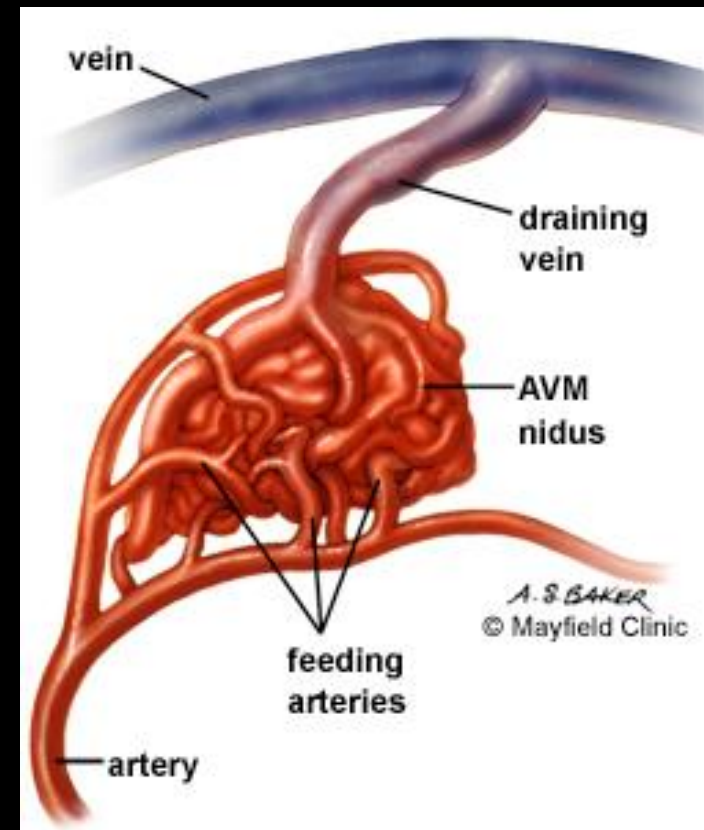

ARTERIOVENOUS MALFORMATION

- Congenital vascular lesion
- Direct connection between arteries and veins without intervening capillary bed
- 0.005-0.6%
- Men 55%
- Presentation:
 - Hemorrhage
 - Seizures
 - Headaches
- Diagnosis: NCCT, MRI, Angio

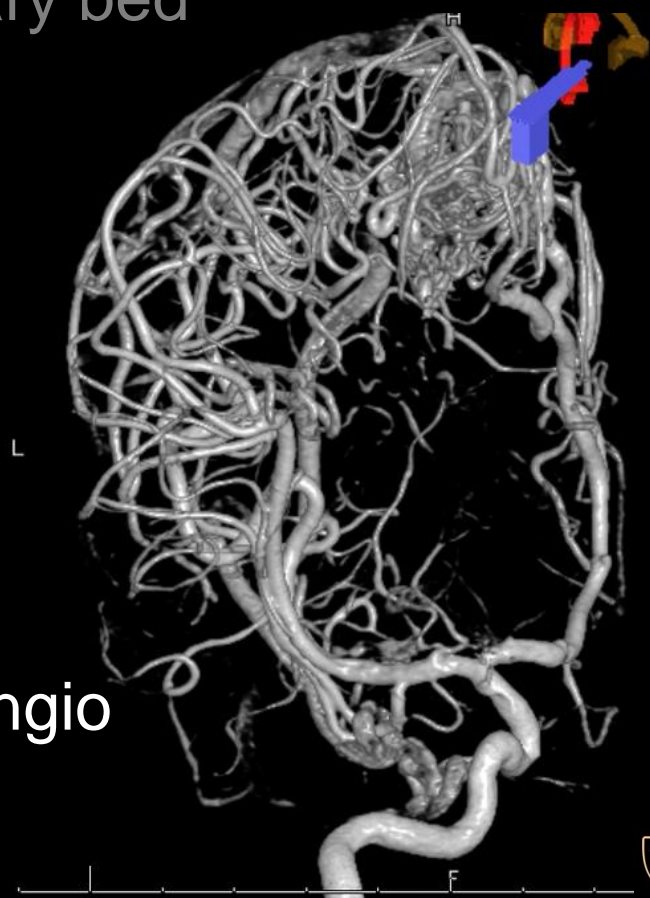

SHADE/SURF

LAO/RAO -170
CRAN/CAUD (

Medical management with or without interventional therapy for unruptured brain arteriovenous malformations (ARUBA): a multicentre, non-blinded, randomised trial

J P Mohr, Michael K Parides*, Christian Stapf*, Ellen Moquete, Claudia S Moy, Jessica R Overbey, Rustam Al-Shahi Salman, Eric Vicaut, William L Young†, Emmanuel Houdart, Charlotte Cordonnier, Marco A Stefani, Andreas Hartmann, Rüdiger von Kummer, Alessandra Biondi, Joachim Berkefeld, Catharina J M Klijn, Kirsty Harkness, Richard Libman, Xavier Barreau, Alan J Moskowitz, for the international ARUBA investigators‡*



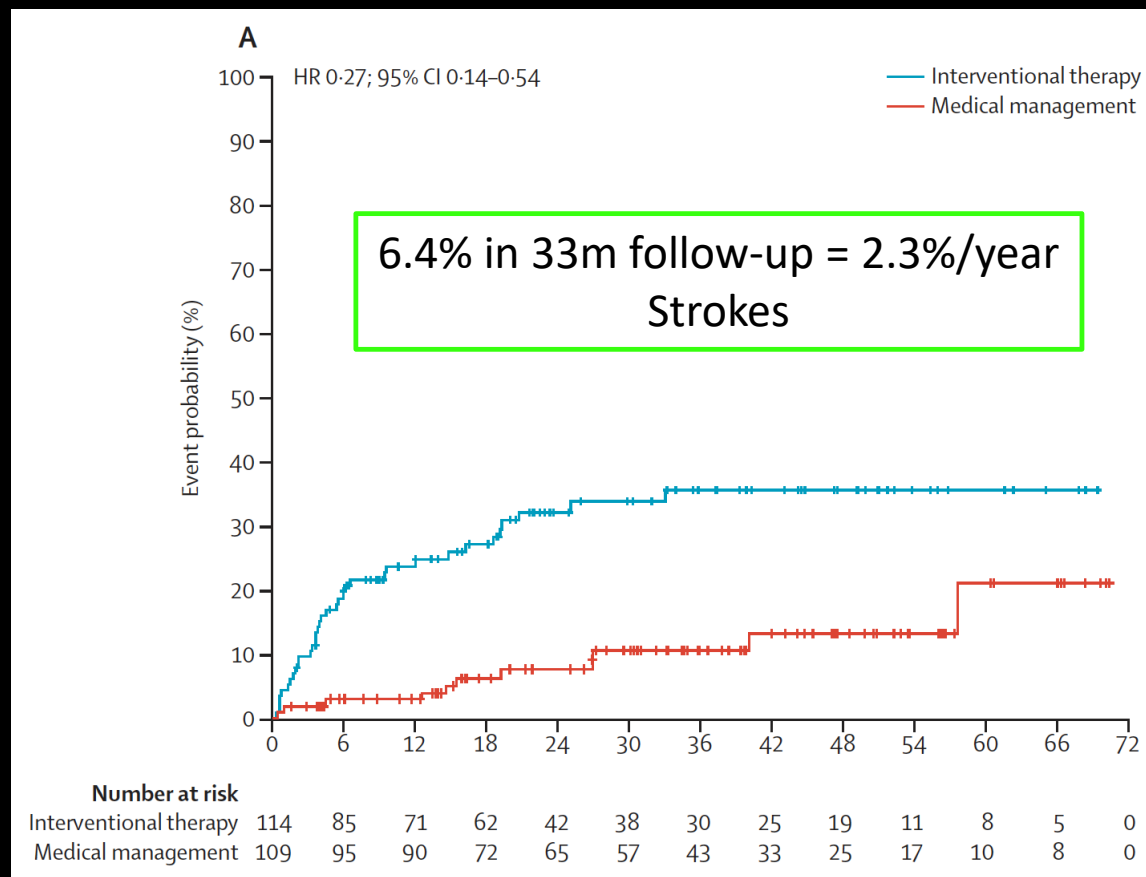

ARTERIOVENOUS MALFORMATION

- 27yo developed headaches during pregnancy
- First pregnancy; 26 weeks



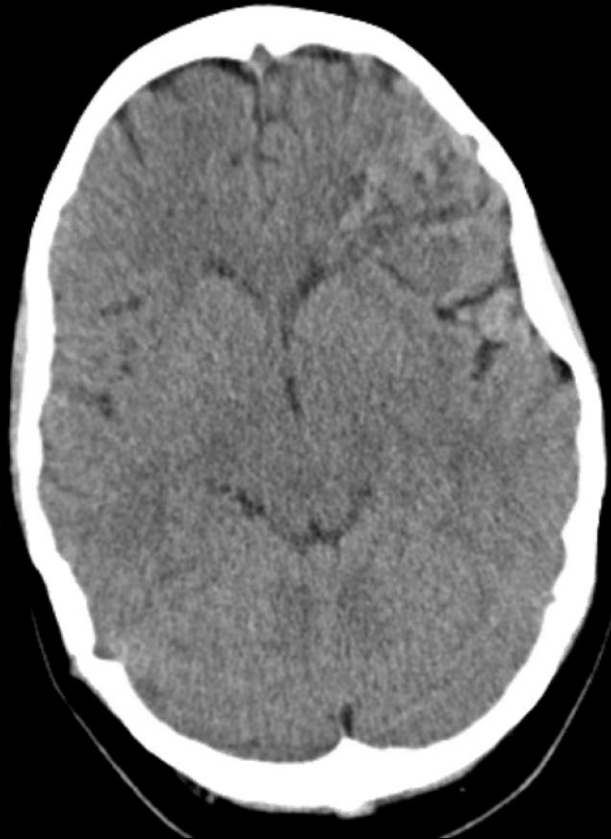

Last

ARTERIOVENOUS MALFORMATION

- 32 weeks
- Acute neurological deterioration
- GCS 11 / NIHSS 15



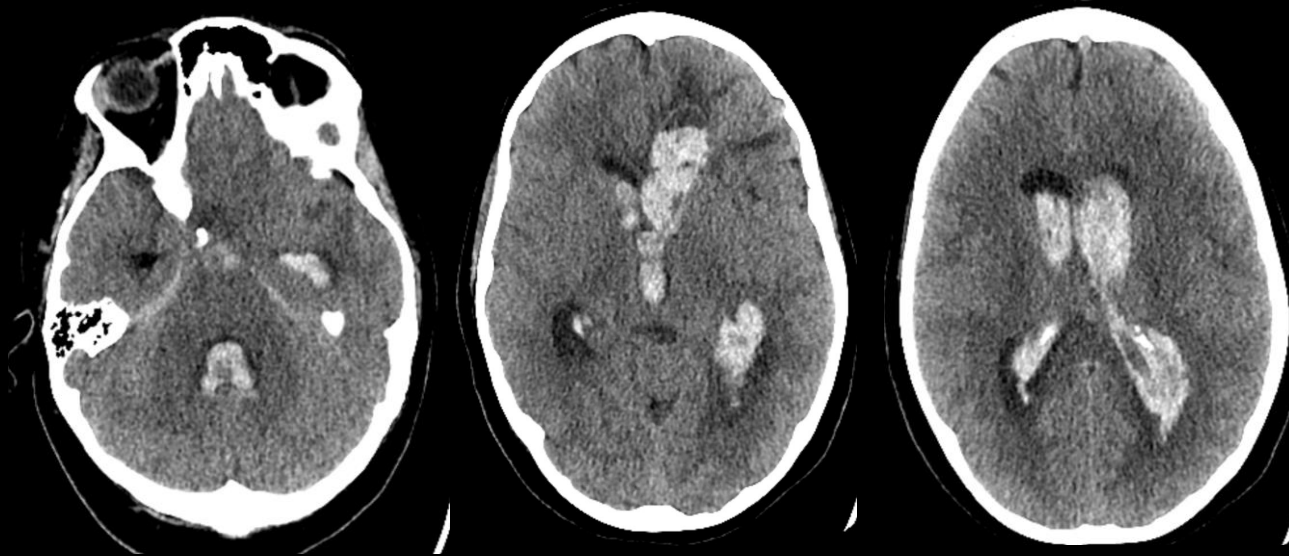

ARTERIOVENOUS MALFORMATION



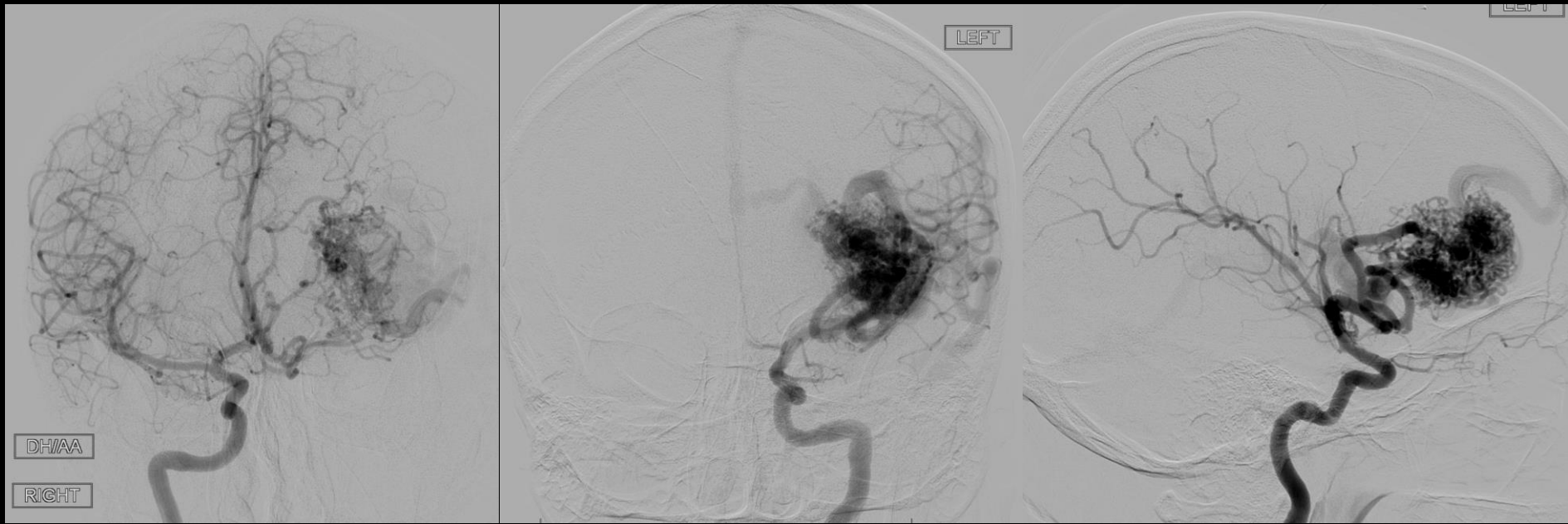

ARTERIOVENOUS MALFORMATION



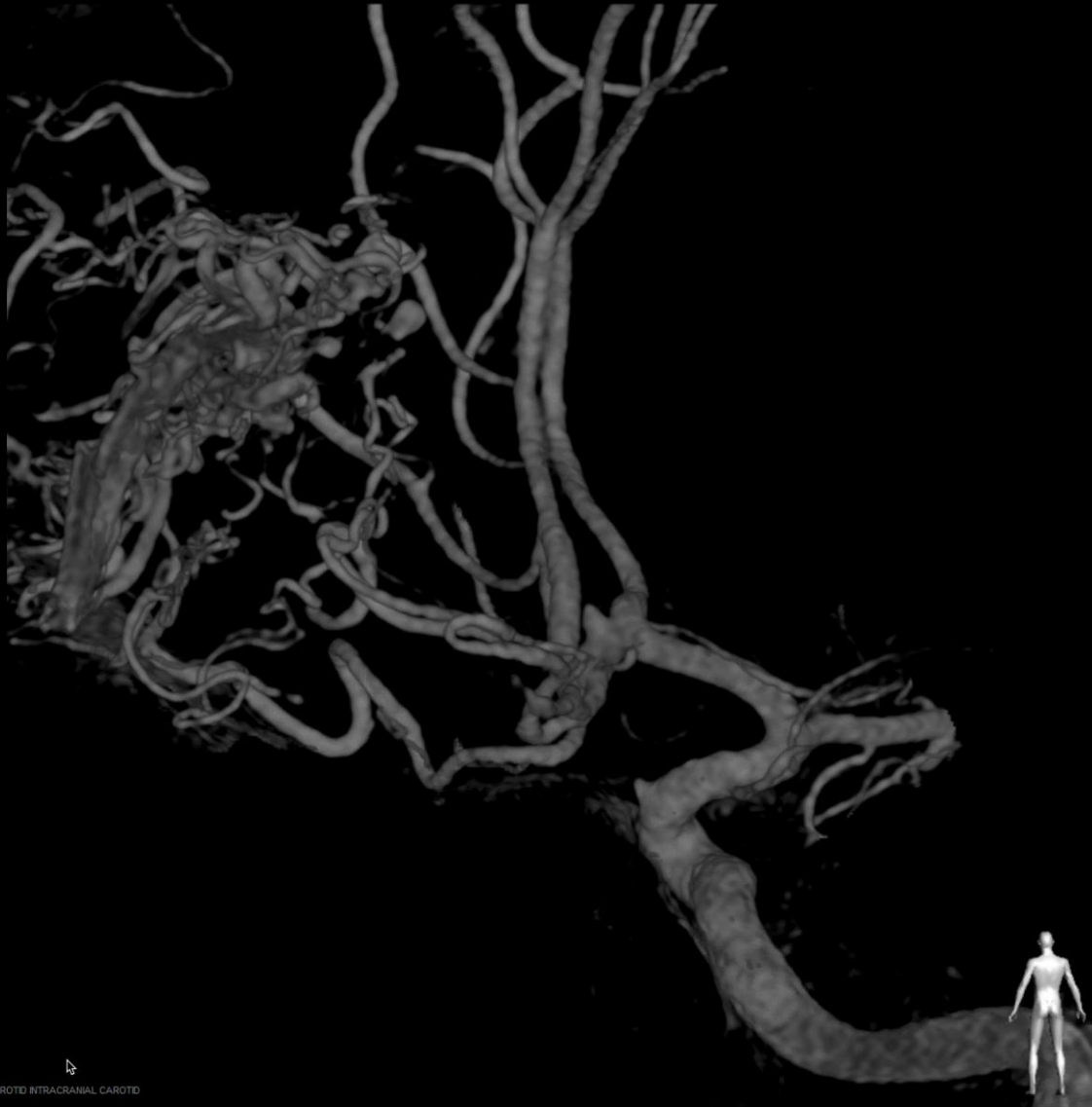

Last Image Insert: 07/05/201
A
IP: 10.1
Zoo

ARTERIOVENOUS MALFORMATION



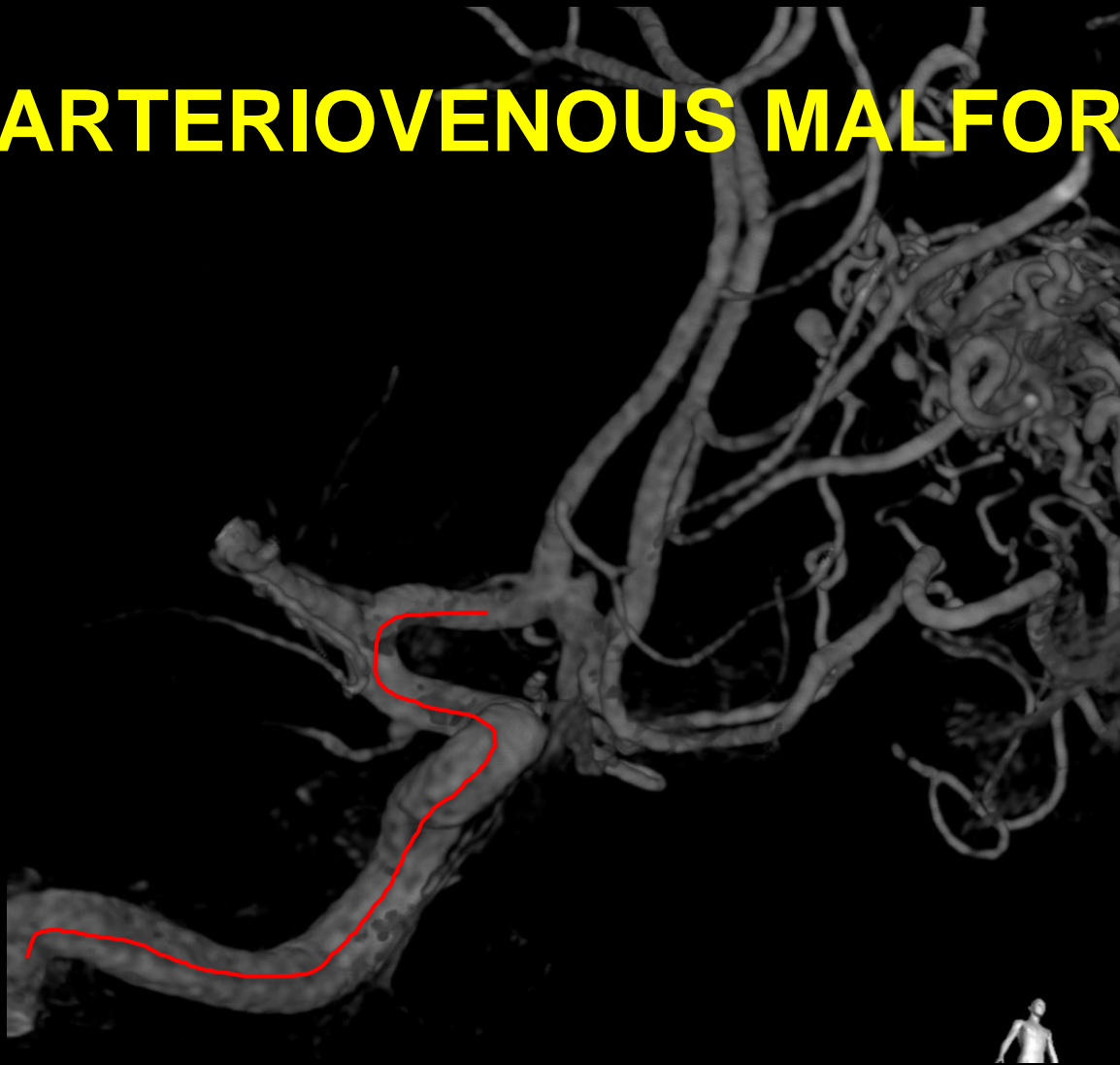

ARTERIOVENOUS MALFORMATION



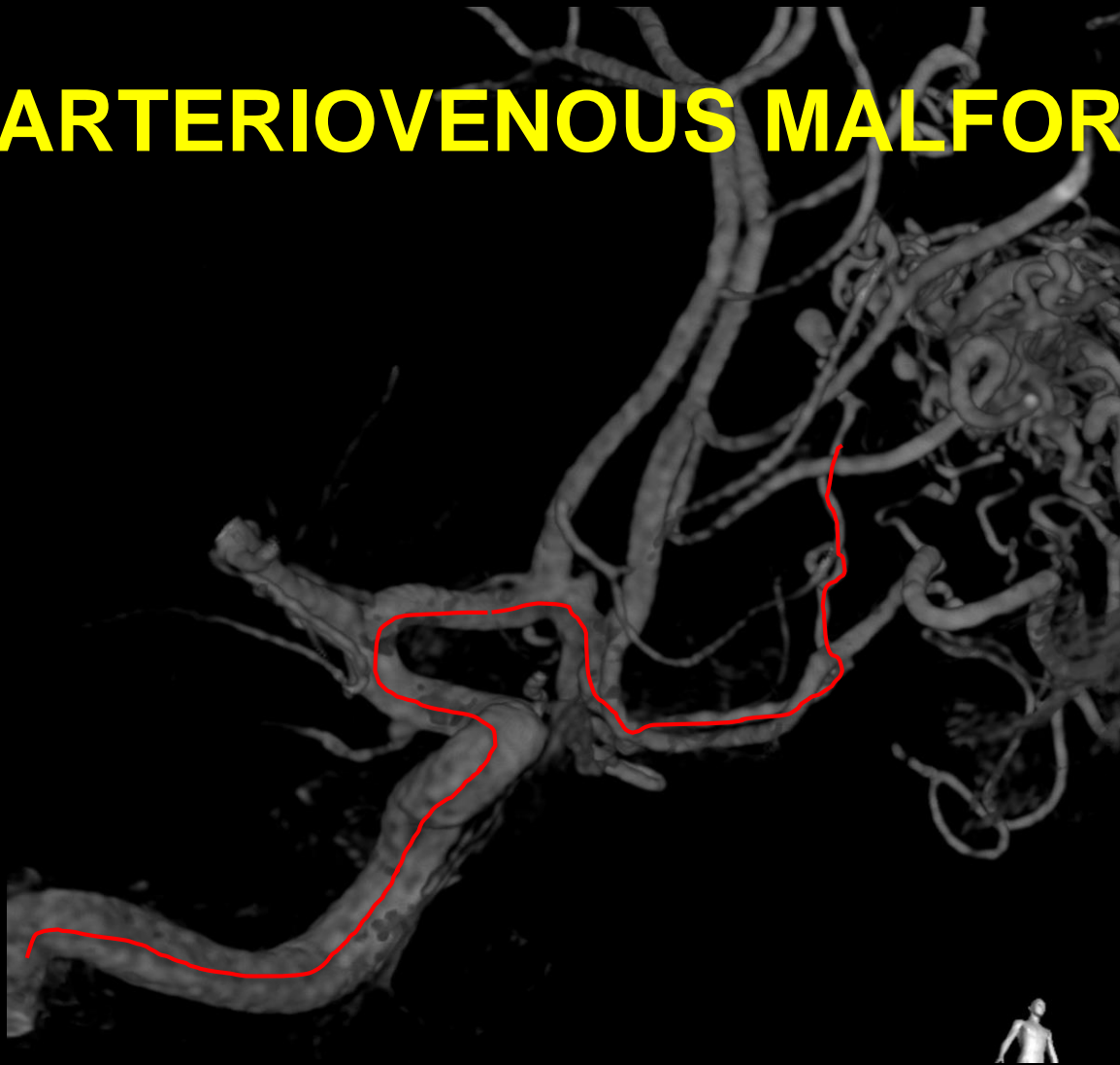

ARTERIOVENOUS MALFORMATION



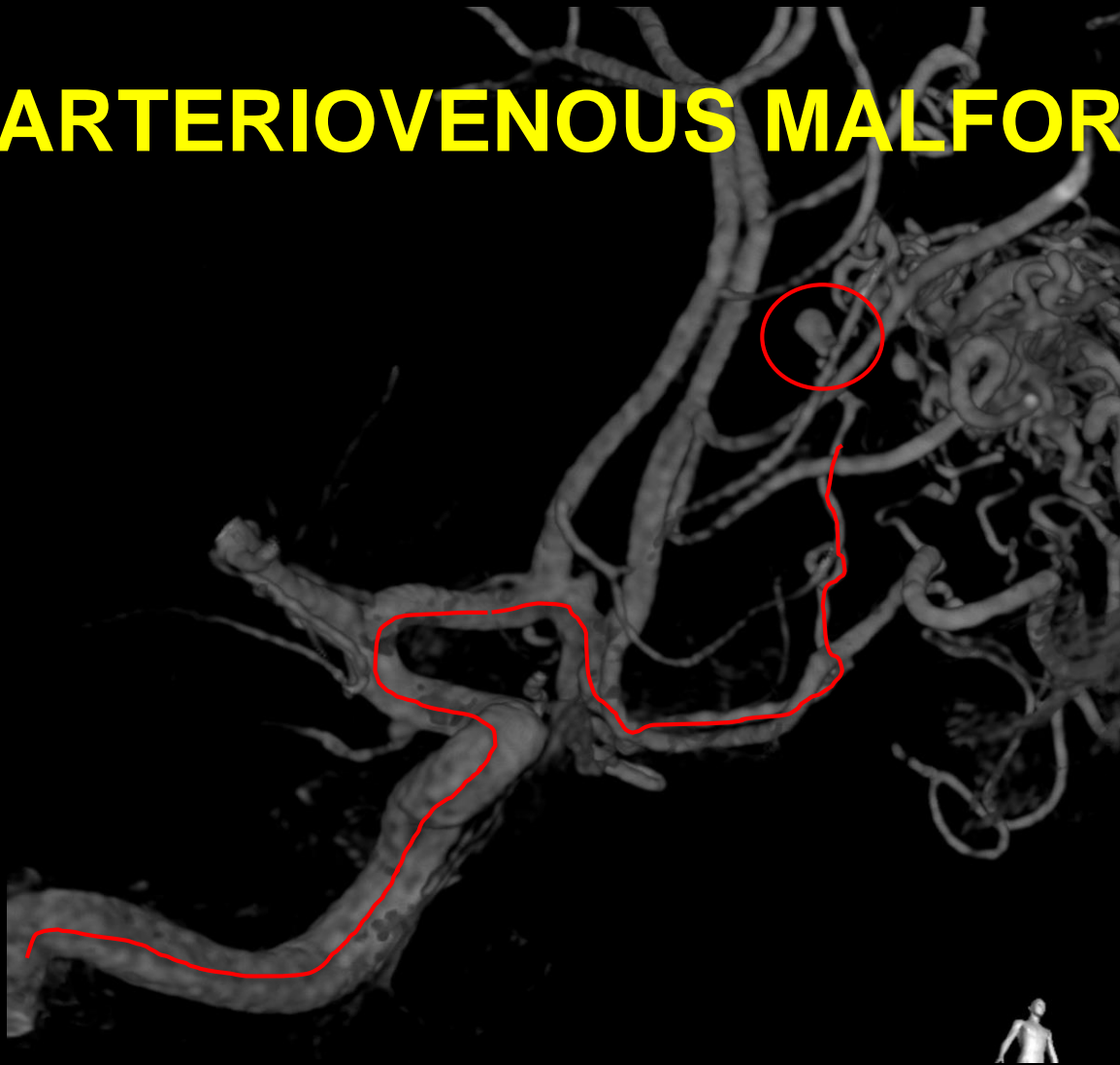

ARTERIOVENOUS MALFORMATION



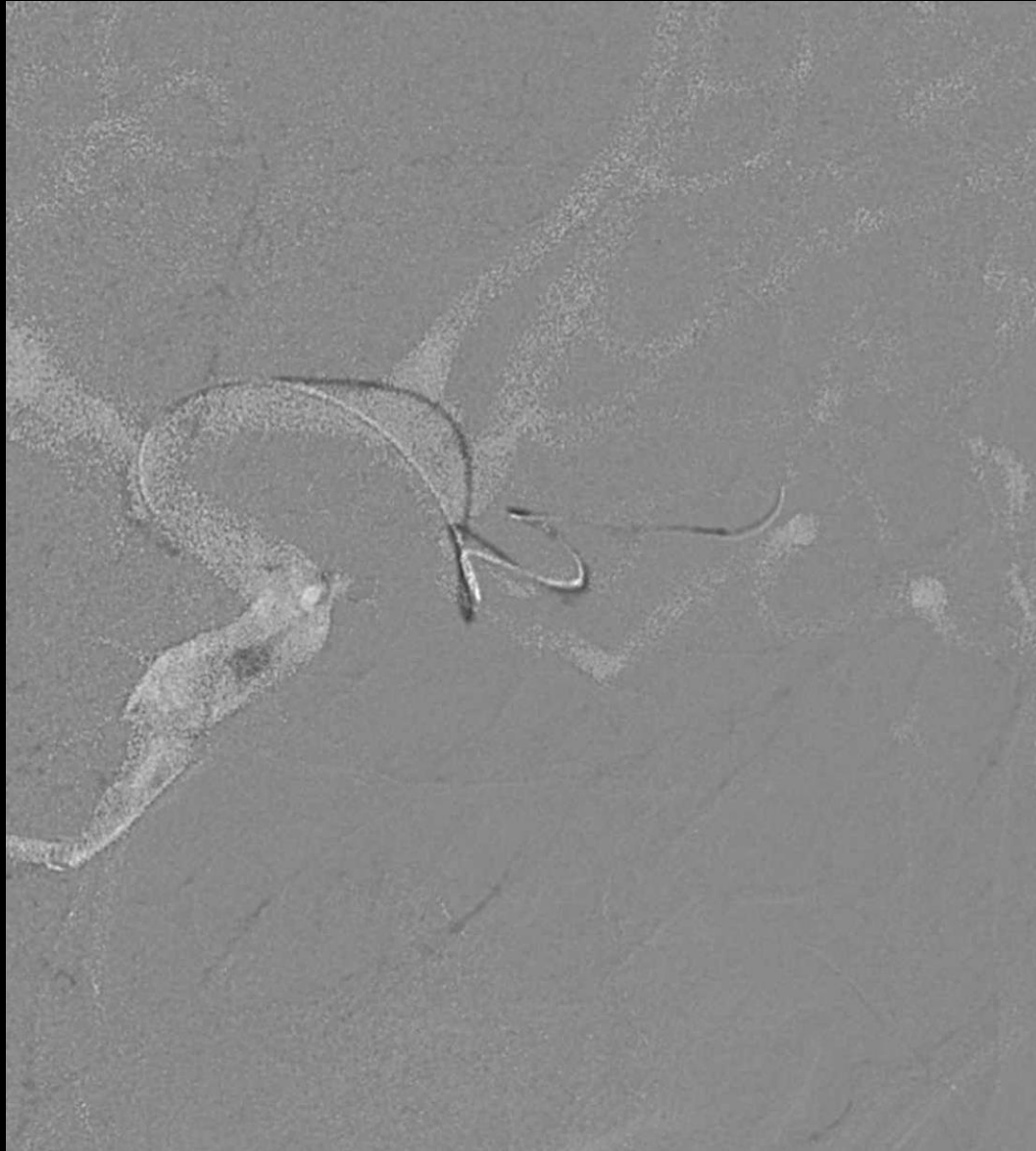

ARTERIOVENOUS MALFORMATION



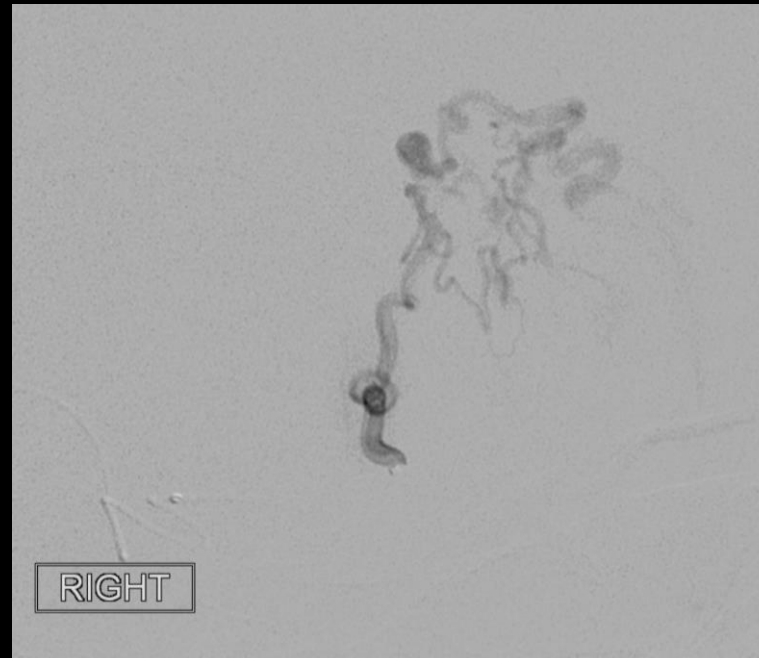

ARTERIOV



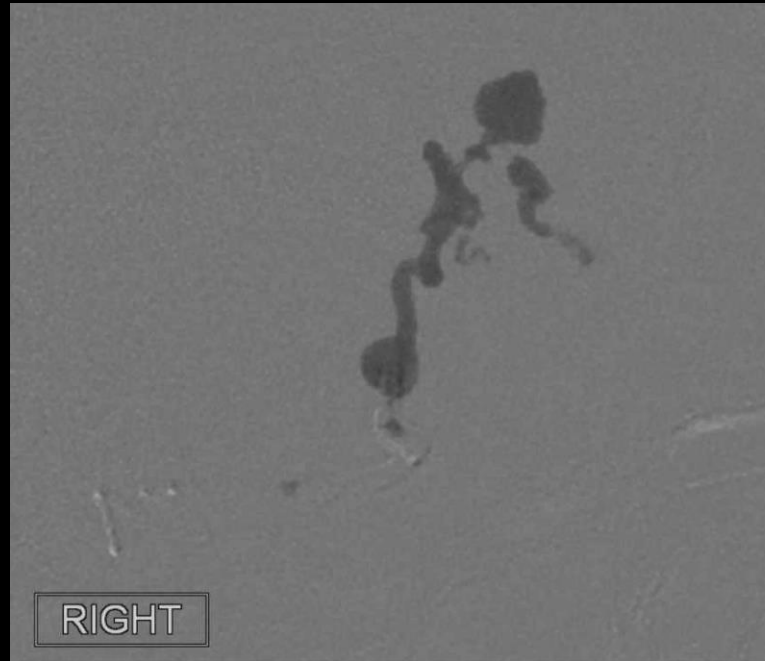

ARTERIOVENOUS MALFORMATION



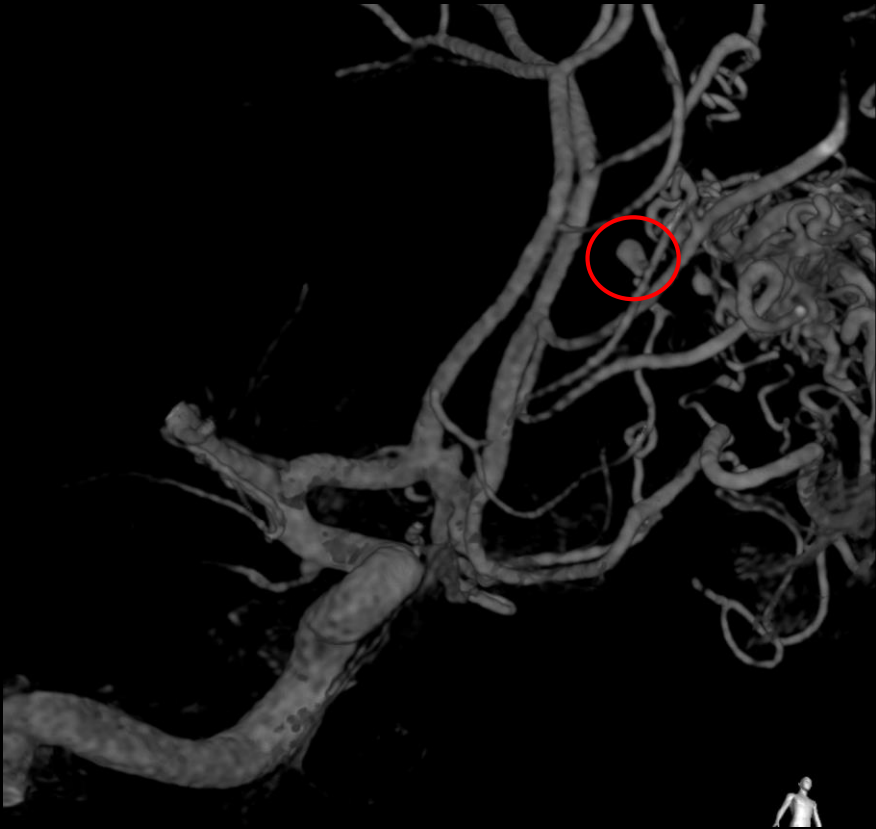

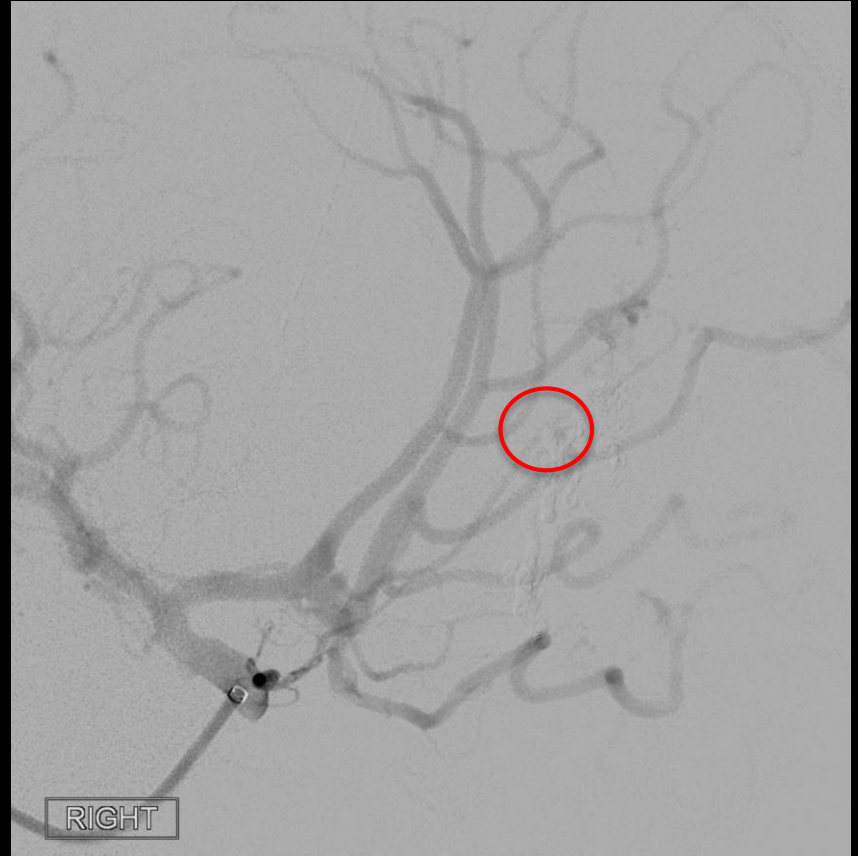

ARTERIOVENOUS MALFORMATION

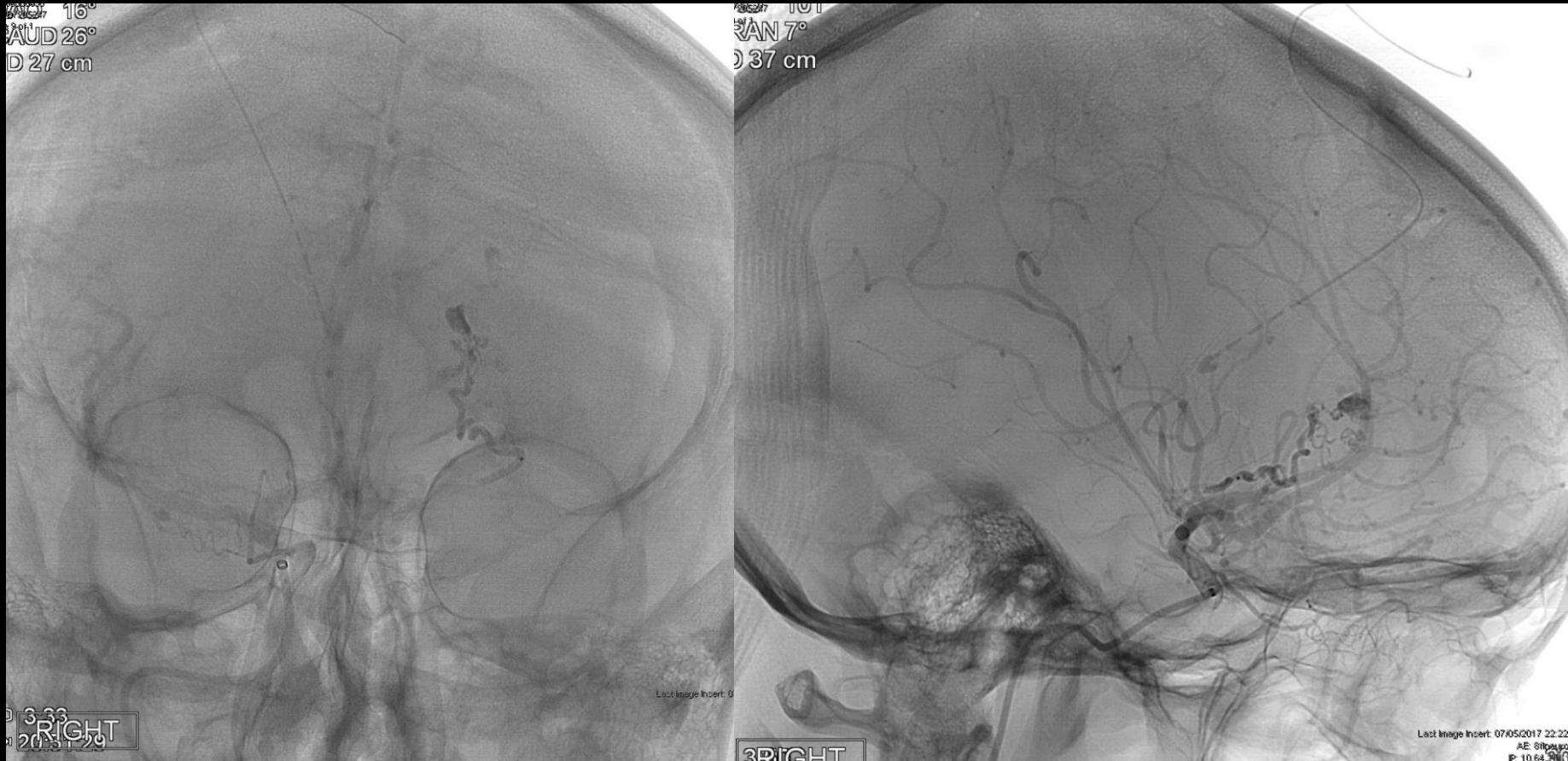

ARTERIOVENOUS MALFORMATION



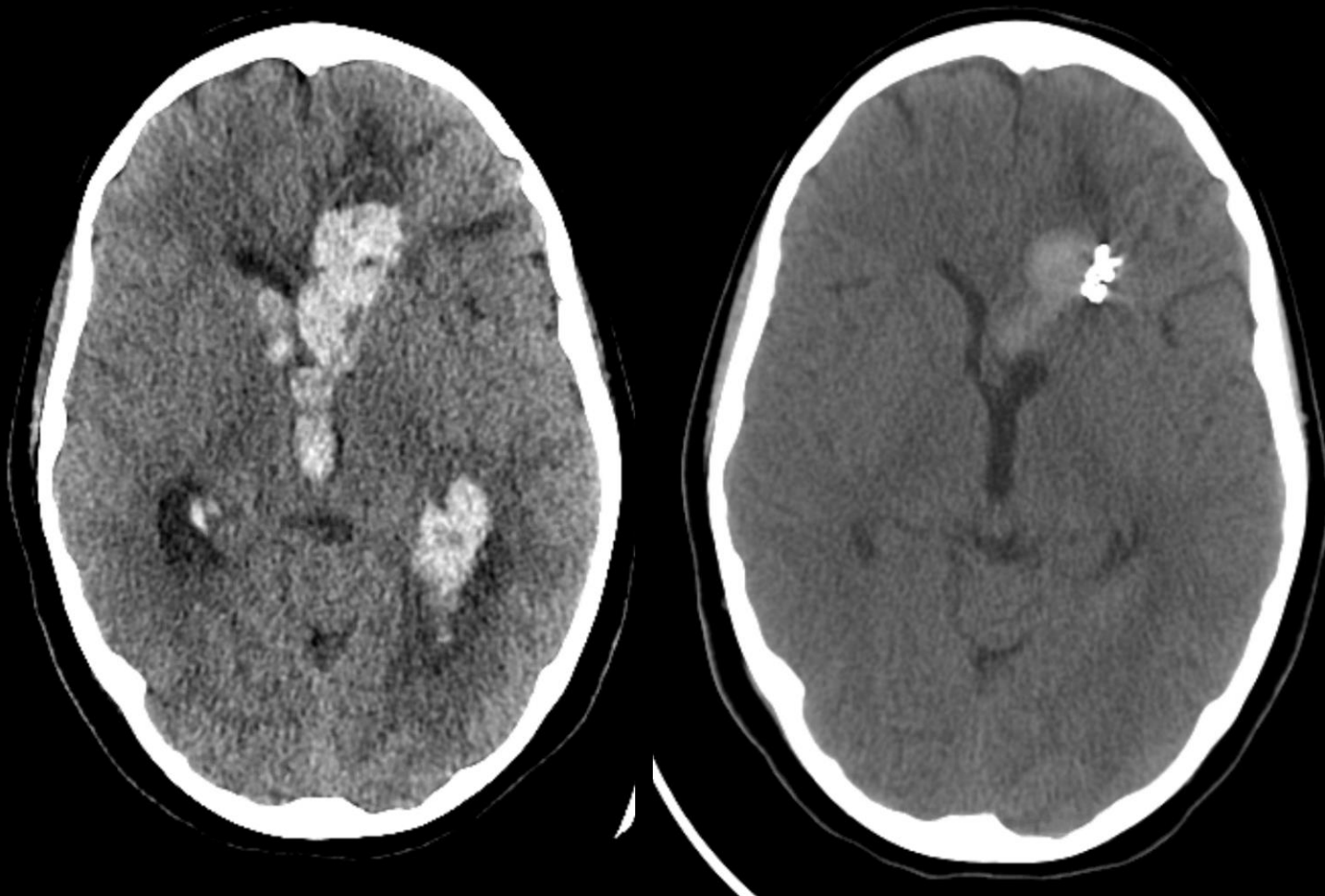

CEREBRAL VENOUS THROMBOSIS

- 0.5-1% of all strokes
- Stasis of the blood, changes in the vessel wall, changes in the blood composition.
- Clotting of the venous sinuses



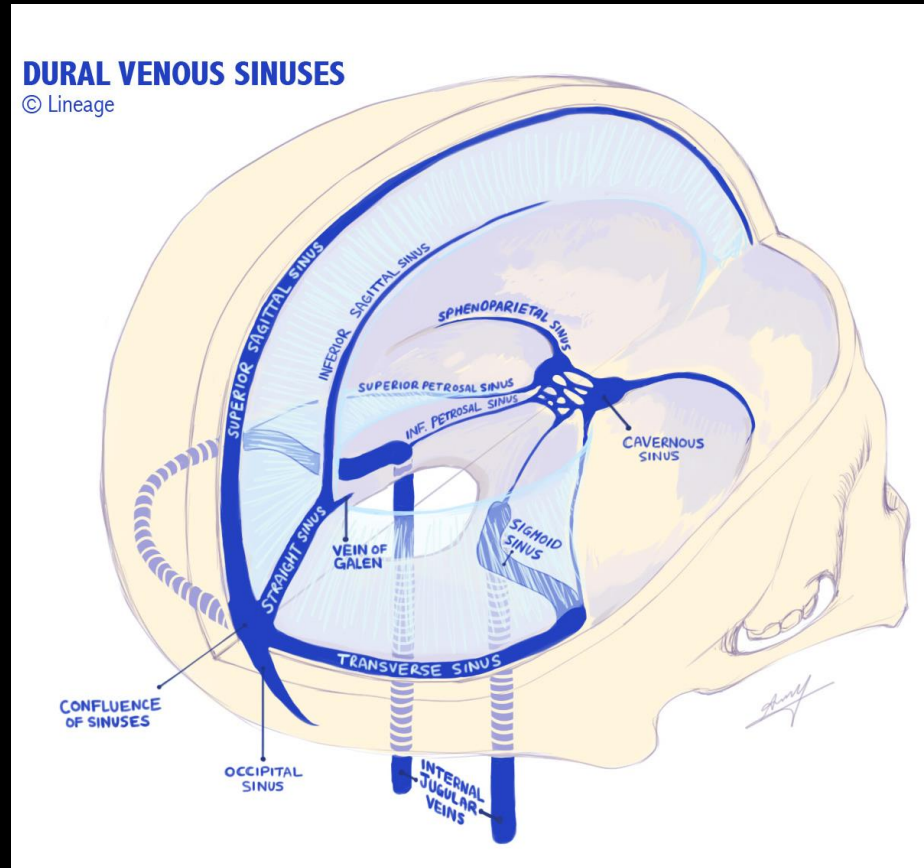

CEREBRAL VENOUS THROMBOSIS

- Prior medical conditions
 - eg, thrombophilias, inflammatory bowel disease
- Transient situations
 - eg, pregnancy, dehydration, infection
- Selected medications
 - eg, oral contraceptives, substance abuse)
- Unpredictable events
 - eg, head trauma)

CEREBRAL VENOUS THROMBOSIS

Pregnancy and Puerperium

- Causes of transient prothrombotic states.
- Approximately 2% of pregnancy-associated strokes are attributable to CVT.
- 50% of CVT occur during pregnancy (most in 3rd trimester) or puerperium (6-8w / 80%).

Oral Contraceptives

- 96% of CVT cases were using oral contraceptives

CEREBRAL VENOUS THROMBOSIS

- Diagnostic Challenge
- Increased intracranial pressure
- Headaches (90%)
- Seizures
- Focal neurology changes
- Hemorrhages



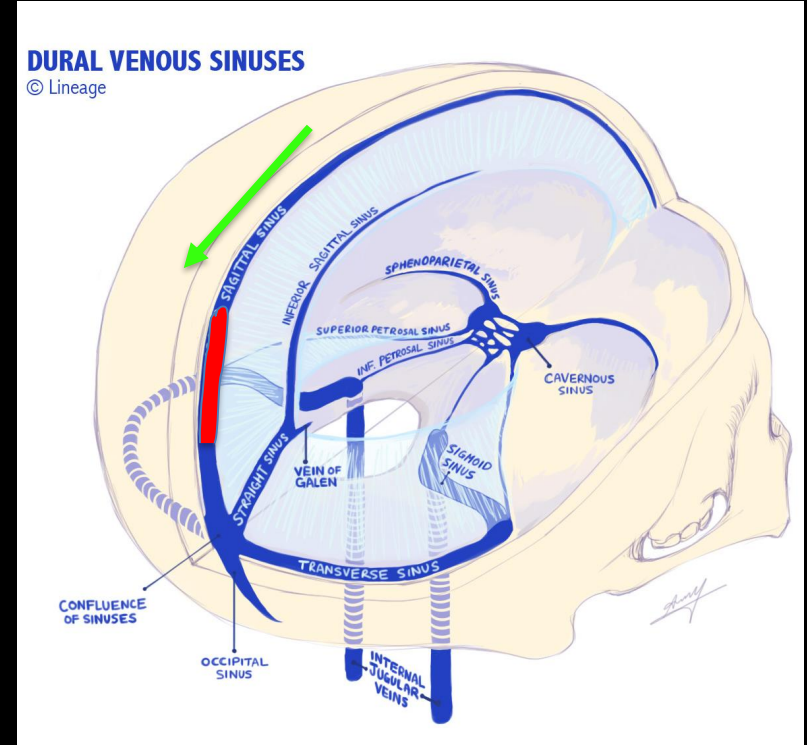

CEREBRAL VENOUS THROMBOSIS

- Diagnostic Challenge
- Increased intracranial pressure
- Headaches (90%)
- Seizures
- Focal neurology changes
- Hemorrhages



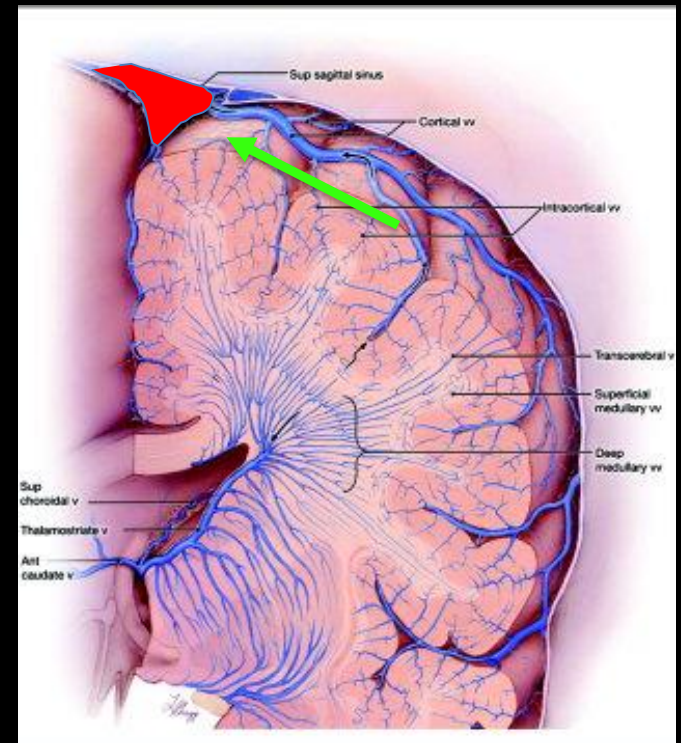

CEREBRAL VENOUS THROMBOSIS

- IMAGING



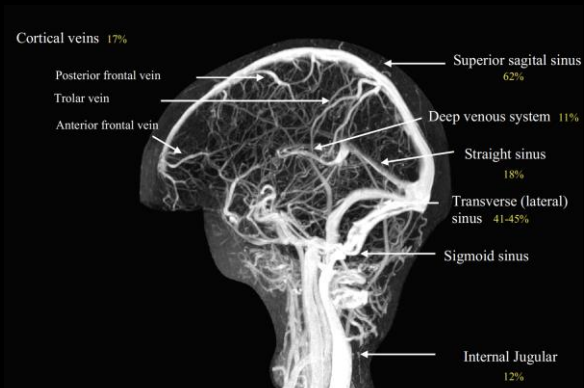

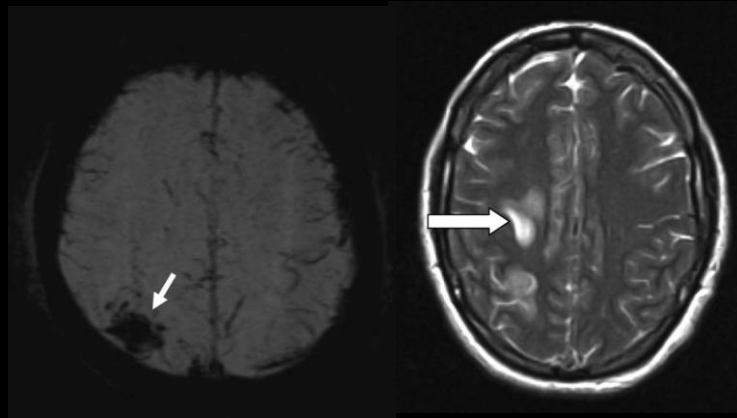

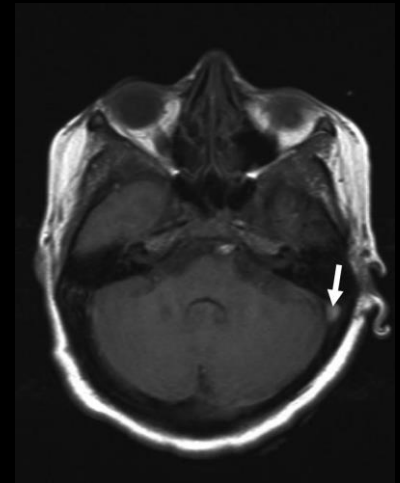

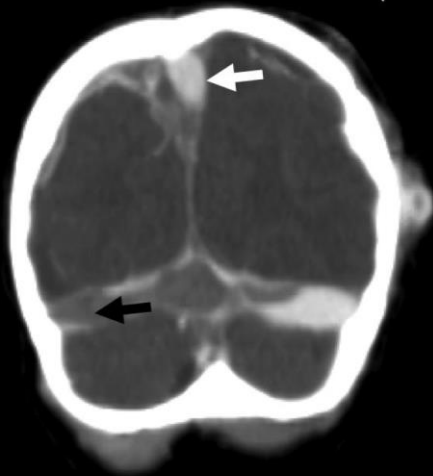

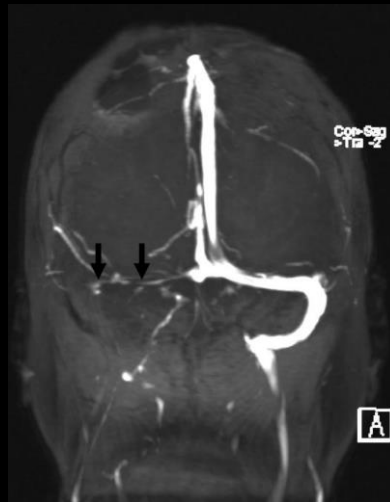

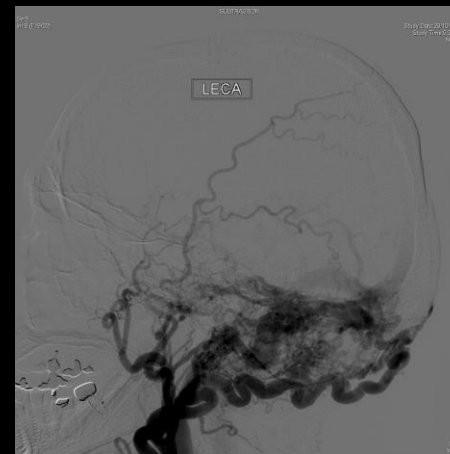

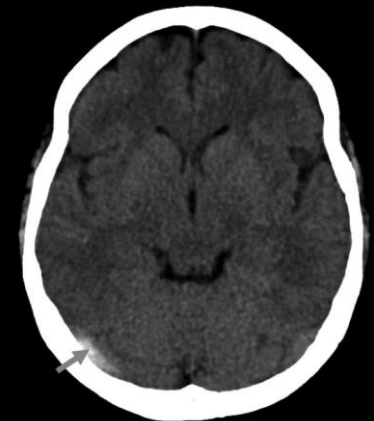

CEREBRAL VENOUS THROMBOSIS

- IMAGING



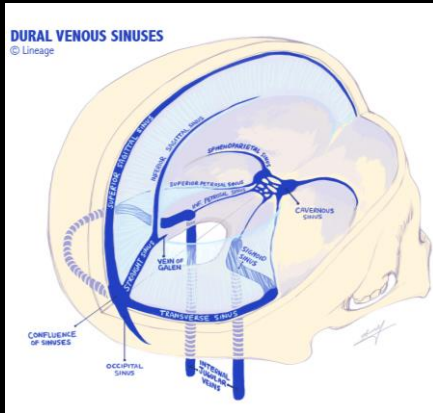

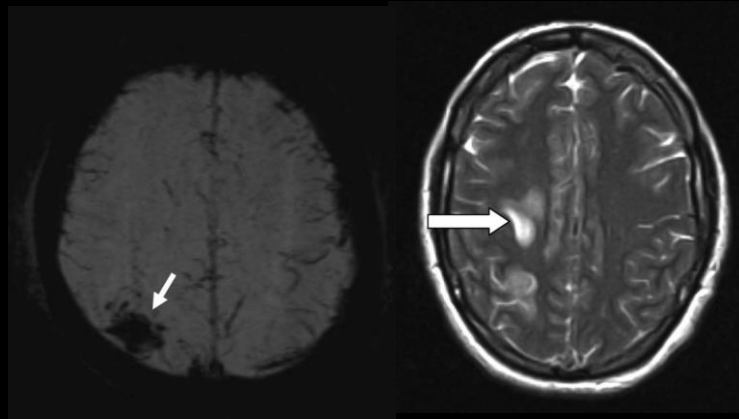

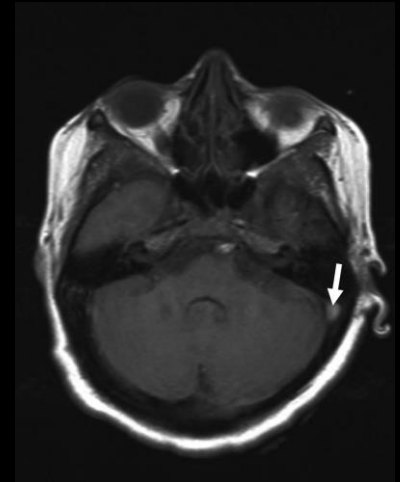

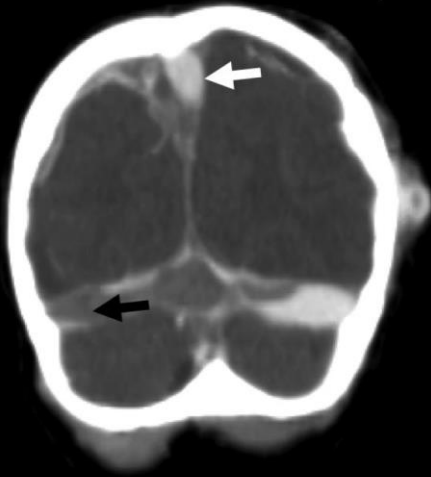

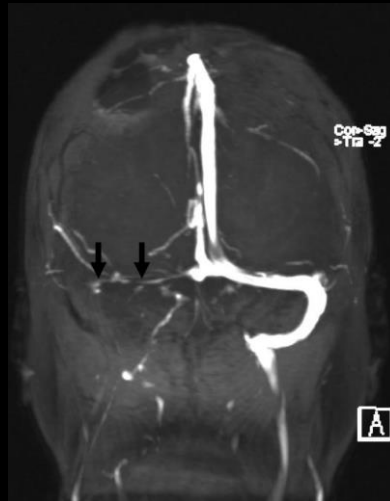

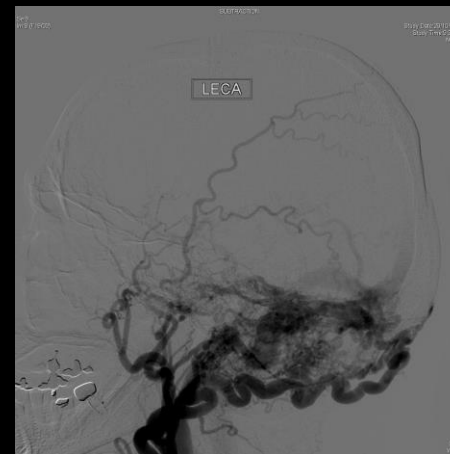

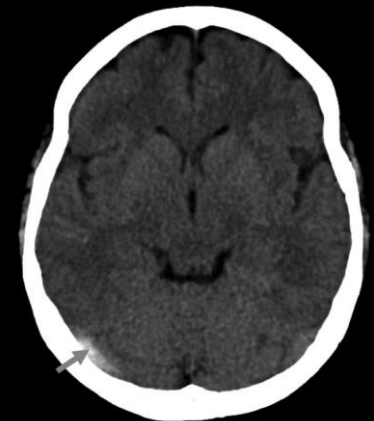

CEREBRAL VENOUS THROMBOSIS

TREATMENT

- Symptomatic treatment
- Anticoagulation
- Catheter therapy

CEREBRAL VENOUS THROMBOSIS

- 44yo
- On OCP
- Developed headache which progressed to hemiparesis
- Admitted to OSH
- Diagnosed with SSS thrombosis
- Started on anticoagulation
- Called 2/2 worsening edema
- Hemicraniectomy with significant



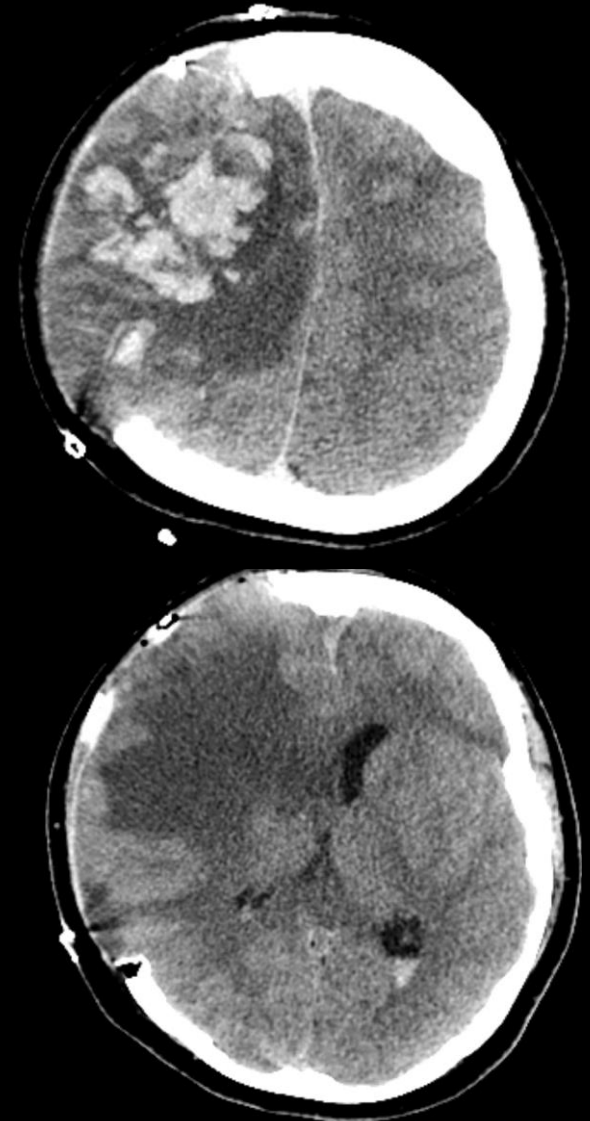

CEREBRAL VENOUS THROMBOSIS

- 44yo
- On OCP
- Developed headache which progressed to hemiparesis
- Admitted to OSH
- Diagnosed with SSS thrombosis
- Started on anticoagulation
- Called 2/2 worsening edema
- Hemicraniectomy with significant



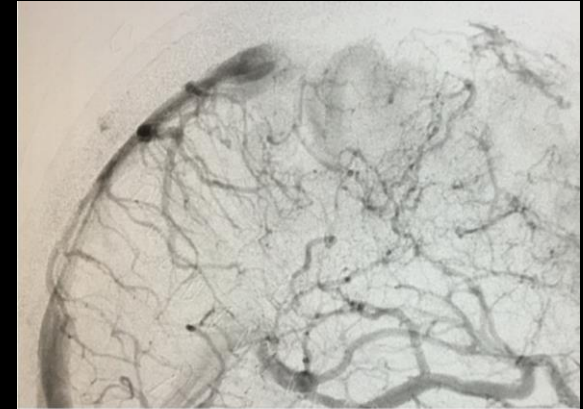

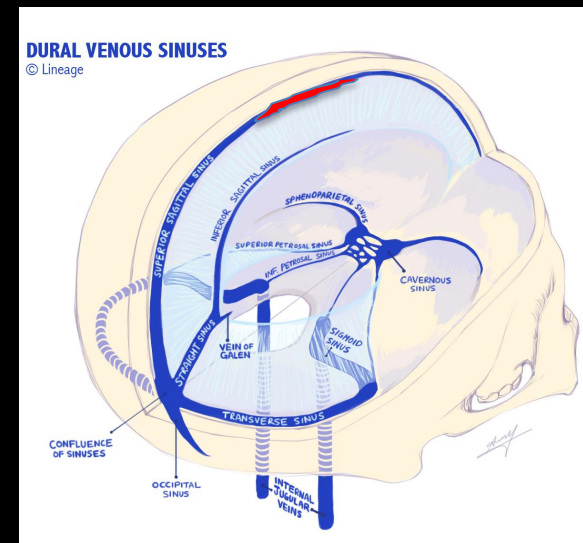

CEREBRAL VENOUS THROMBOSIS

- 44yo
- On OCP
- Developed headache which progressed to hemiparesis
- Admitted to OSH
- Diagnosed with SSS thrombosis
- Started on anticoagulation
- Called 2/2 worsening edema
- Hemicraniectomy with significant

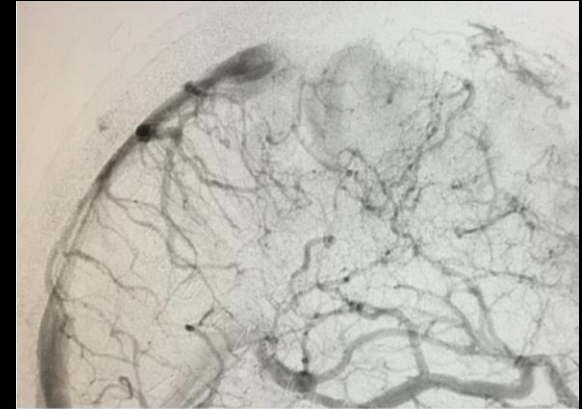

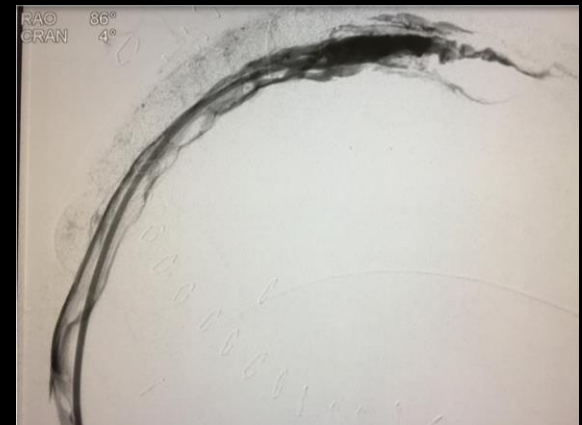

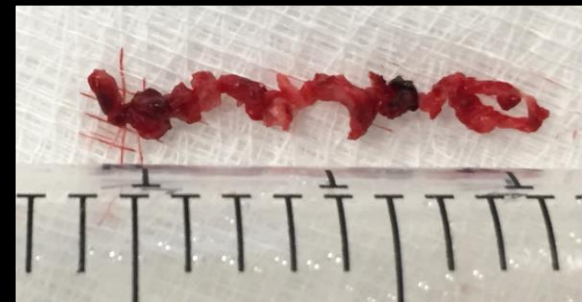

ARTERIAL STROKE

- Highest risk in post partum period
- Pregnancy specific causes
- Eclampsia
- Choriocarcinoma
- Amniotic fluid embolism
- Post partum angiopathy
- Post-partum cardiomyopathy



LARGE VESSEL OCCLUSION





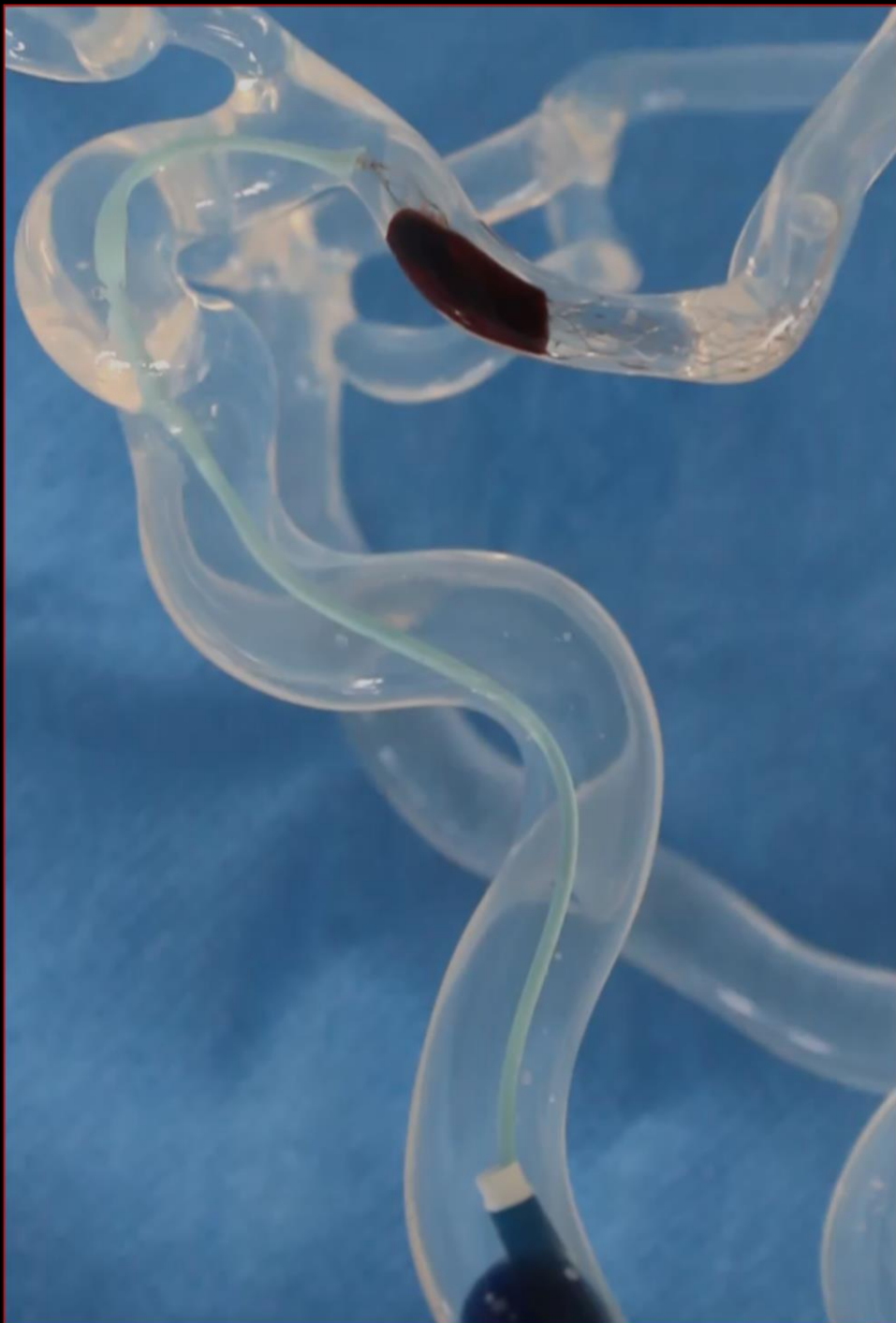

Retriever with Balloon Guide (only)

2015

THE NEW ENGLAND JOURNAL OF MEDICINE

ORIGINAL ARTICLE

A Randomized Trial of Intraarterial Treatment for Acute Ischemic Stroke

O.A. Berkhemer, P.S.S. Fransen, D. Beumer, L.A. van den Berg, H.F. Lingsma, A.J. Yoo, W.J. Schonewille, J.A. Vos, J. Staals, J. Hofmeijer, J. P.A. Brouwer, B.J. Emmi, E.J. van Dijk, J. de Vries, B.A.A.M. van Hasselt, P.C. Vroomen, O. Eshq, A.V. Tielbeek, H.M. den H, E.W. Steyerberg, H.Z. Flad, L.F.M. Beenen, R. van den A. van der Lugt, R.J. van fo

THE NEW ENGLAND JOURNAL OF MEDICINE

ORIGINAL ARTICLE

Randomized Assessment of Rapid Endovascular Treatment of Ischemic Stroke

M. Goyal, A.M. Demchuk, B.K. Menon, M. Foca, I.I. Remmel, I. Thornton, D. Rov, T.G. Jovin, R.A. Willinsky, B.L. Sa, W.J. Montaner, A.Y. Poppe, K.J. D. Williams, O.Y. Bang, B.V. C.A. Holmstedt, B. Jankowitz, S.-I. Sohn, R.H. Swartz, P.A. B, A. Weill, S. Subramaniam, T.T. Sajobi, and M.D. Hi

THE NEW ENGLAND JOURNAL OF MEDICINE

ORIGINAL ARTICLE

Endovascular Therapy for Ischemic Stroke with Perfusion-Imaging Selection

B.C.V. Campbell, P.J. Mitchell, T.J. Kleinig, H.M. Dewey, L. Churilov, N. Yassi, B. Yan, R.J. Dowling, M.A. Simpson, F. Miteff, B.S. Steinfort, M. Prigling, T. Wijeratne, T.G. Phan, W. L. de Villiers, H. Ma, for th

ORIGINAL ARTICLE

Stent-Retriever Thrombectomy after Intravenous t-PA vs. t-PA Alone in Stroke

Jeffrey L. Saver, M.D., Mayank Goyal, M.D., Alain Bonafe, M.D., Hans-Christoph Diener, M.D., Ph.D., Elad I. Levy, M.D., Vitor M. Pereira, M.D., Gregory W. Albers, M.D., Christophe Cognard, M.D., David J. Cohen, M.D., Werner Hacke, M.D., Ph.D., Olav Jansen, M.D., Ph.D., Tudor G. Jovin, M.D., Heinrich P. Mattle, M.D., Raul G. Nogueira, M.D., Dileep R. Yavagal, M.D., Blaise W. Baxter, M.D., Demetrius K. Lopes, M.D., Vivek K. Reddy, M.D., R. Oliver C. Singer, M.D., and Reza Jahan, M.D., f

THE NEW ENGLAND JOURNAL OF MEDICINE

ORIGINAL ARTICLE

Thrombectomy within 8 Hours after Symptom Onset in Ischemic Stroke

T.G. Jovin, A. Chamorro, E. Cobo, M.A. de Miquel, C.A. Molina, A. Rovira, L. San Román, J. Serena, S. Abilleira, M. Ribó, M. Millán, X. Urra, P. Cardona, E. López-Cancio, A. Tomasello, C. Castaño, J. Blasco, L. Aja, L. Dorado, H. Quesada, M. Rubiera, M. Hernández-Pérez, M. Goyal, A.M. Demchuk, R. von Kummer, M. Gallofré, and A. Dávalos, for the REVASCAT Trial Investigators*

MR CLEAN

ESCAPE

EXTEND-IA

SWIFT PRIME

REVASCAT

2015

THE NEW ENGLAND JOURNAL of MEDICINE

ORIGINAL ARTICLE

A Randomized Trial of Intraarterial Treatment for Acute Ischemic Stroke

O.A. Berkhemer, P.S.S. Fransen, D. Beumer, L.A. van den Berg, H.F. Lingsma, A.J. Yoo, W.J. Schonewille, J.A. Vos, J. Staals, J. Hofmeier, J.

THE NEW ENGLAND JOURNAL of MEDICINE

MR CLEAN

2015 AHA/ASA Focused Update of the 2013 Guidelines for the Early Management of Patients with Acute Ischemic Stroke Regarding Endovascular Treatment

SW



Together to End Stroke™

Demetrius K. Lopes, M.D., Vivek K. Reddy, M.D., R. Oliver C. Singer, M.D., and Reza Jahan, M.D., f

NEW ENGLAND JOURNAL of MEDICINE

ORIGINAL ARTICLE

Thrombectomy within 8 Hours after Symptom Onset in Ischemic Stroke

T.G. Jovin, A. Chamorro, E. Cobo, M.A. de Miquel, C.A. Molina, A. Rovira, L. San Román, J. Serena, S. Abilleira, M. Ribó, M. Millán, X. Urra, P. Cardona, E. López-Cancio, A. Tomasello, C. Castaño, J. Blasco, L. Alcazar, J. Dorado, H. Quesada, M. Rubiera, M. Hernández-Pérez, M. G. R. von Kummer, M. Gallofré, and A. Dávalos, for the REVA

REVASCAT

MARCUS STROKE & NEUROSCIENCE CENTER



39 yo 2 months pregnant, with acute onset of right weakness, left gaze, and aphasia upon awakening at 4pm. Last known well unknown. OSH: DWI: infarct in left basal ganglia and temp lobe. On arrival at MSNC patient has NIHSS of 17



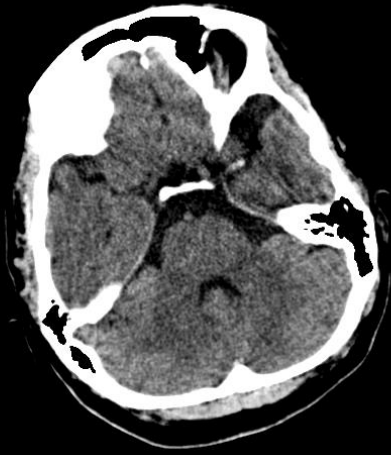

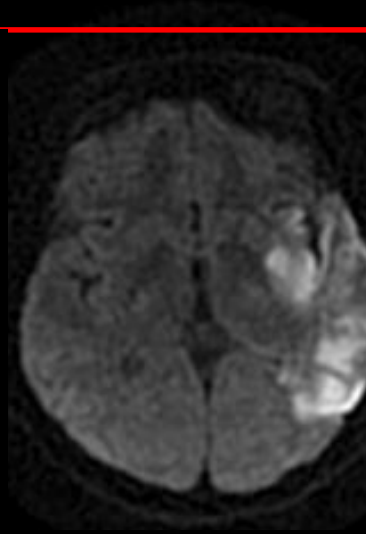

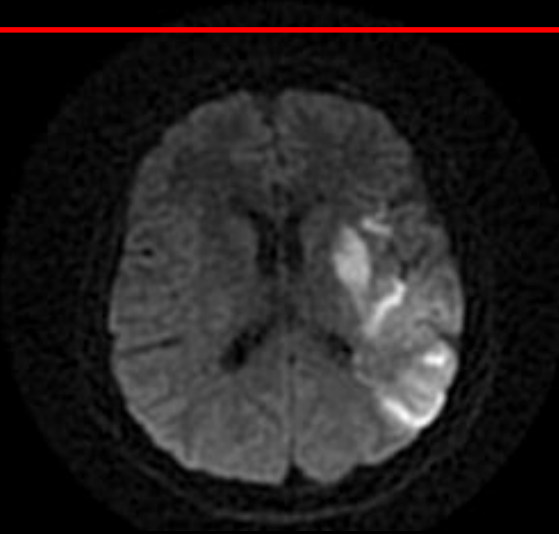

DWI 7:02PM



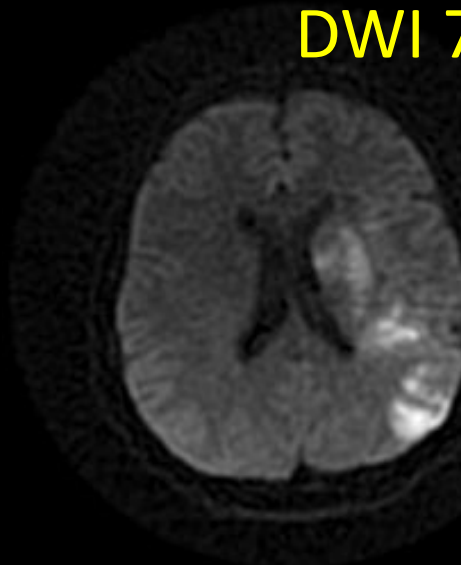

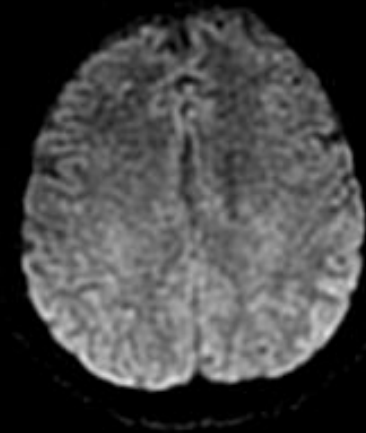

39 yo 2 months pregnant, with acute onset of right hemiplegia, left gaze, and aphasia upon awakening at 4pm. Last known well unknown. OSH: DWI: infarct in left basal ganglia and temp lobe. On arrival at MSNC patient has NIHSS of 17

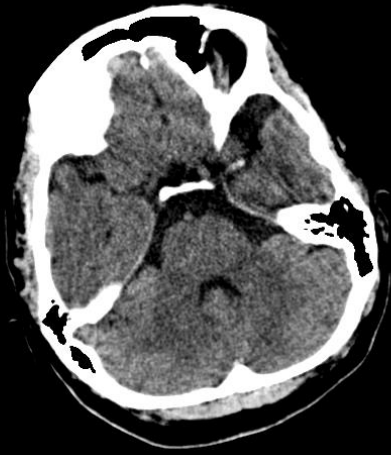

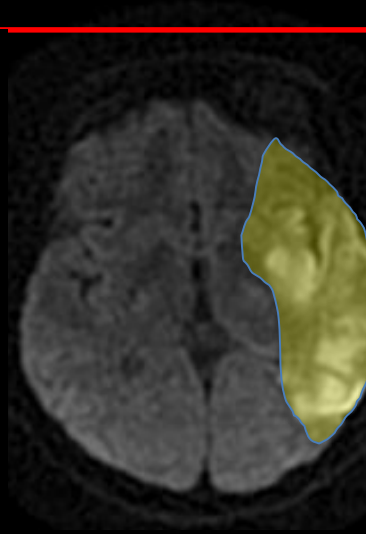

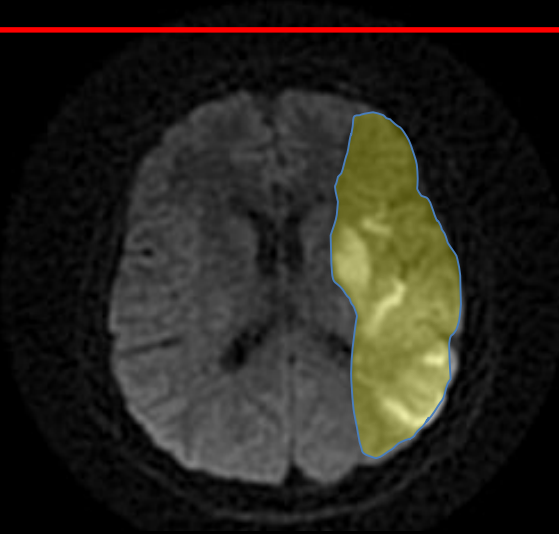

DWI 7:02PM



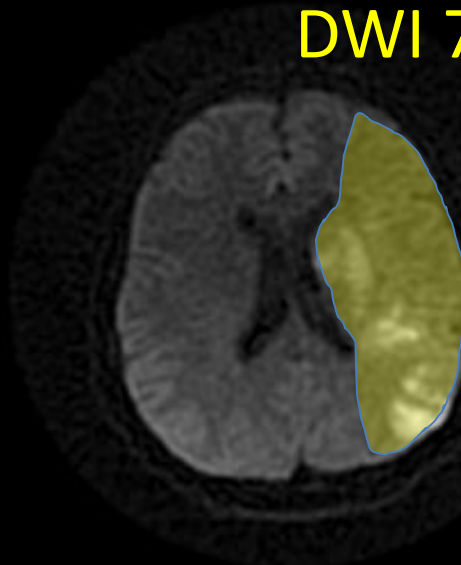

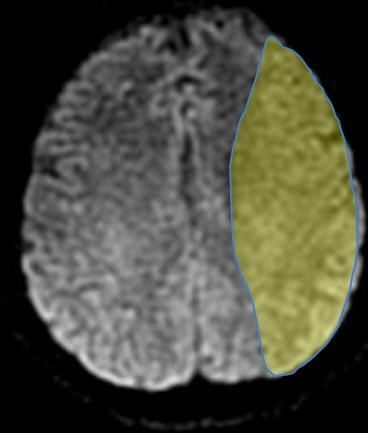

2018 - EXTENDED WINDOW

DAWN

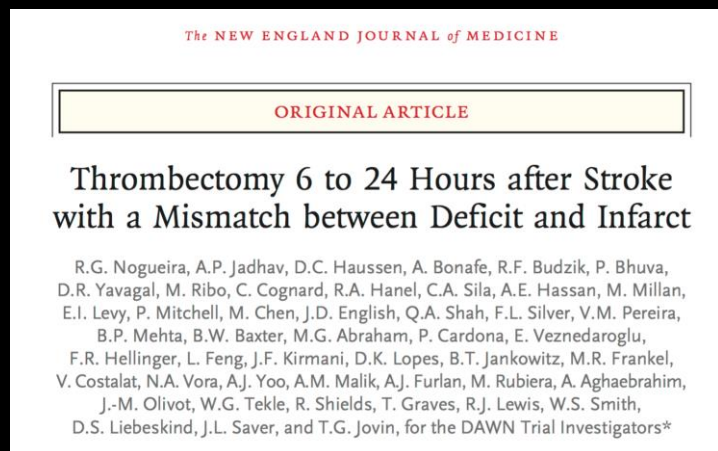

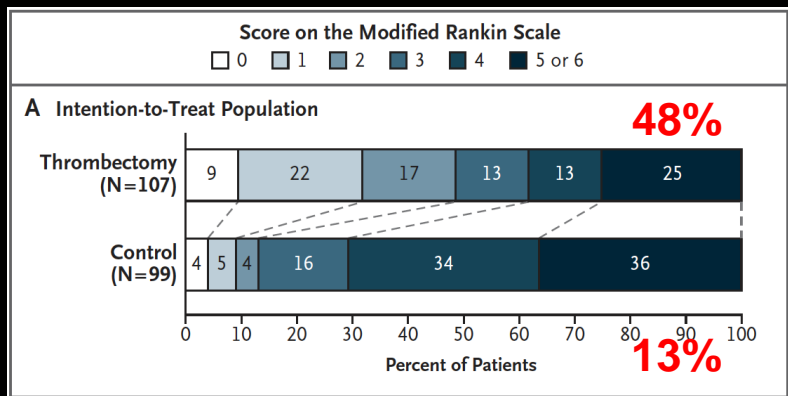

NNT for 90-day independence = 2.8

DEFUSE 3



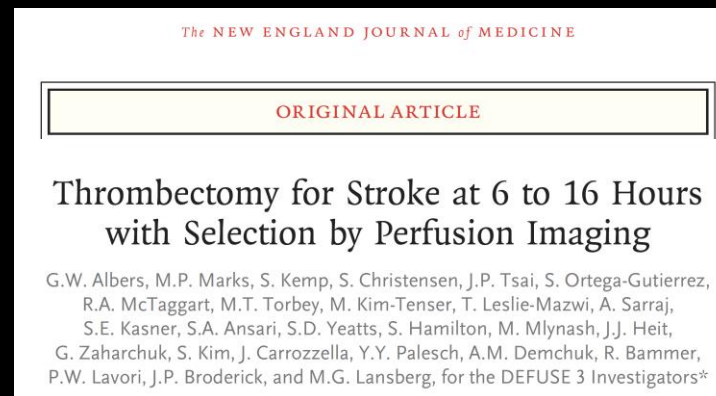

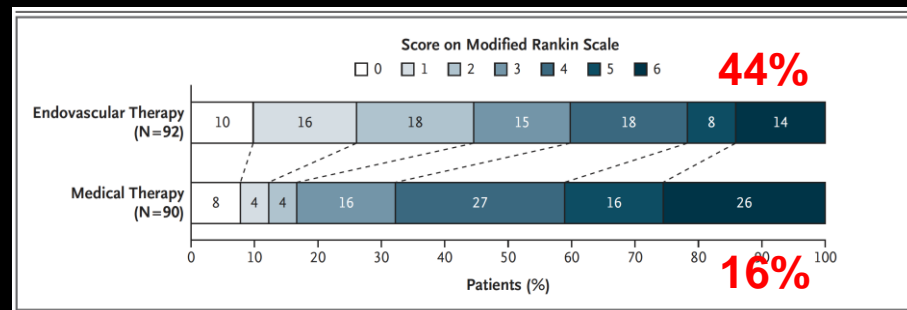

Arterial Access 22:35 - Left M1 Occlusion



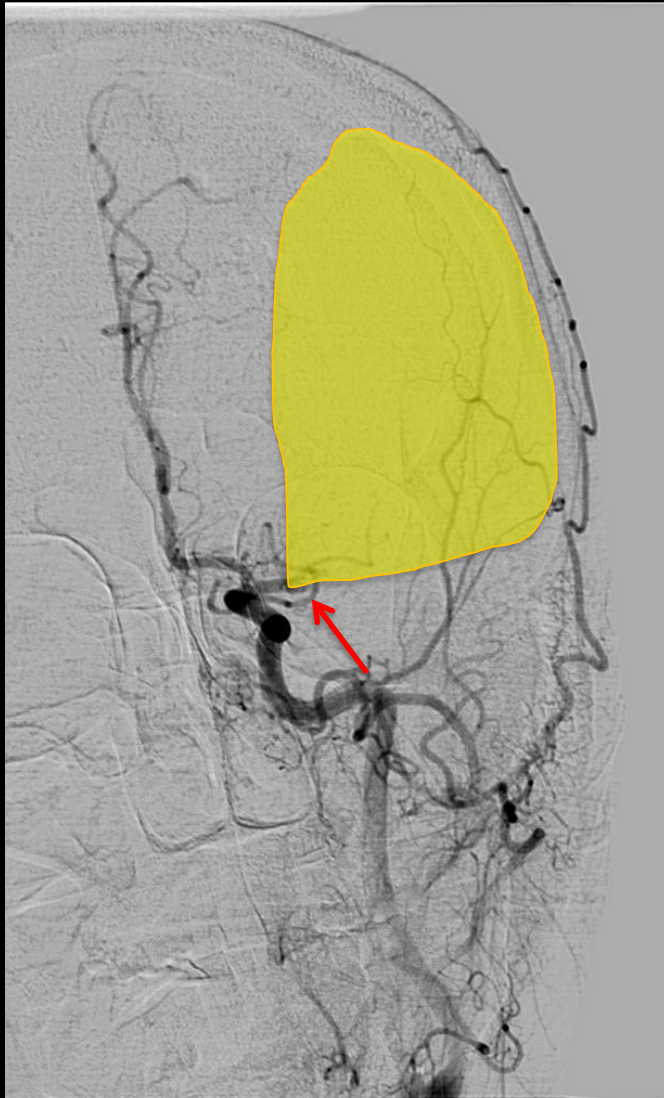

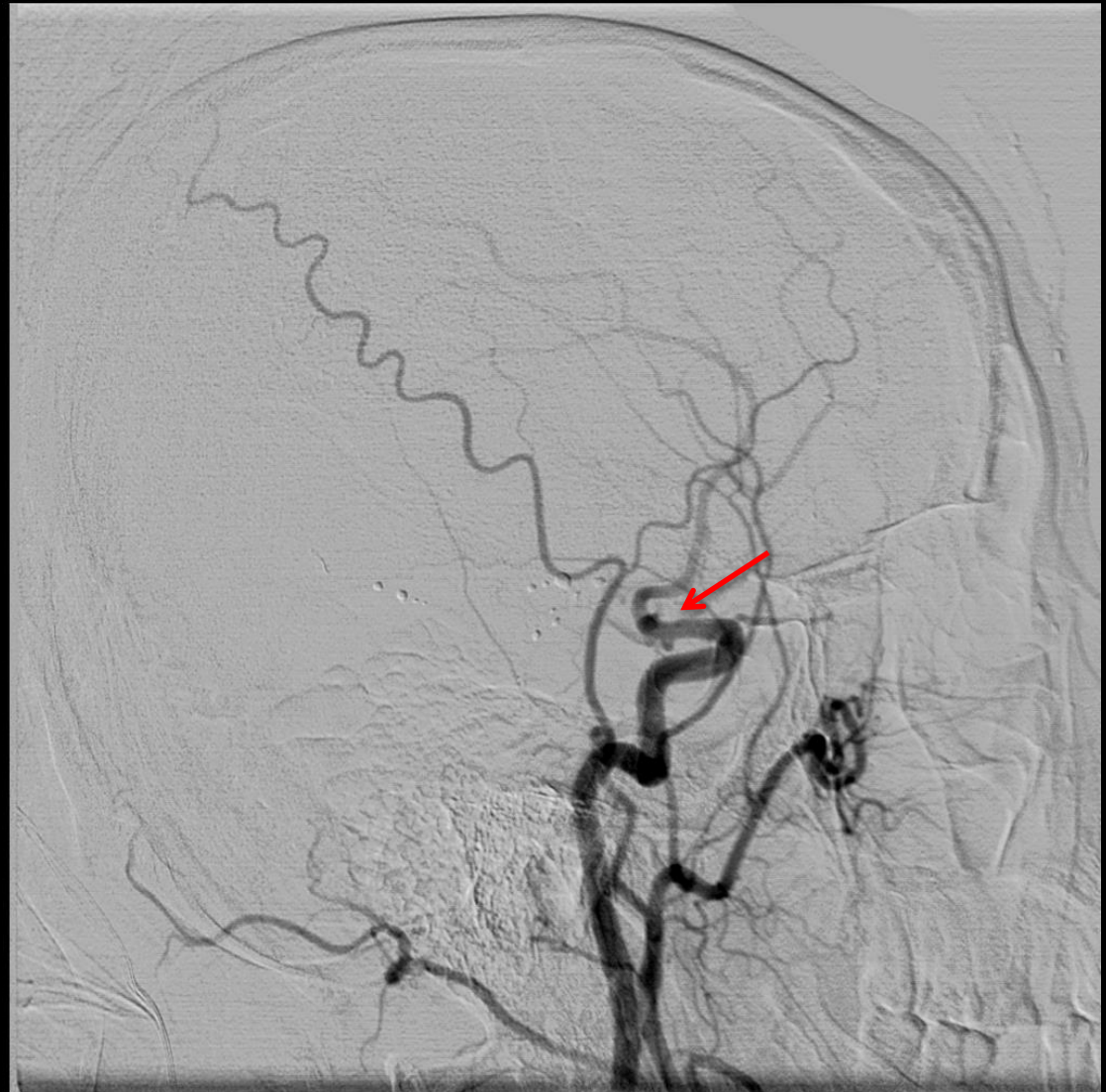

Post Trevo 4x20: Residual Distal M2-M3 Occlusion



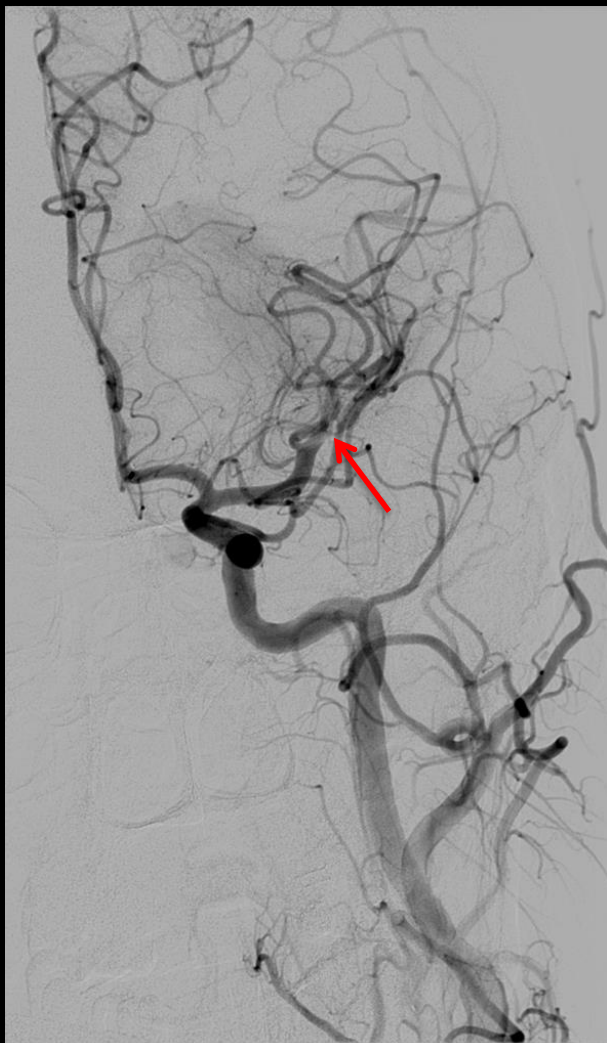

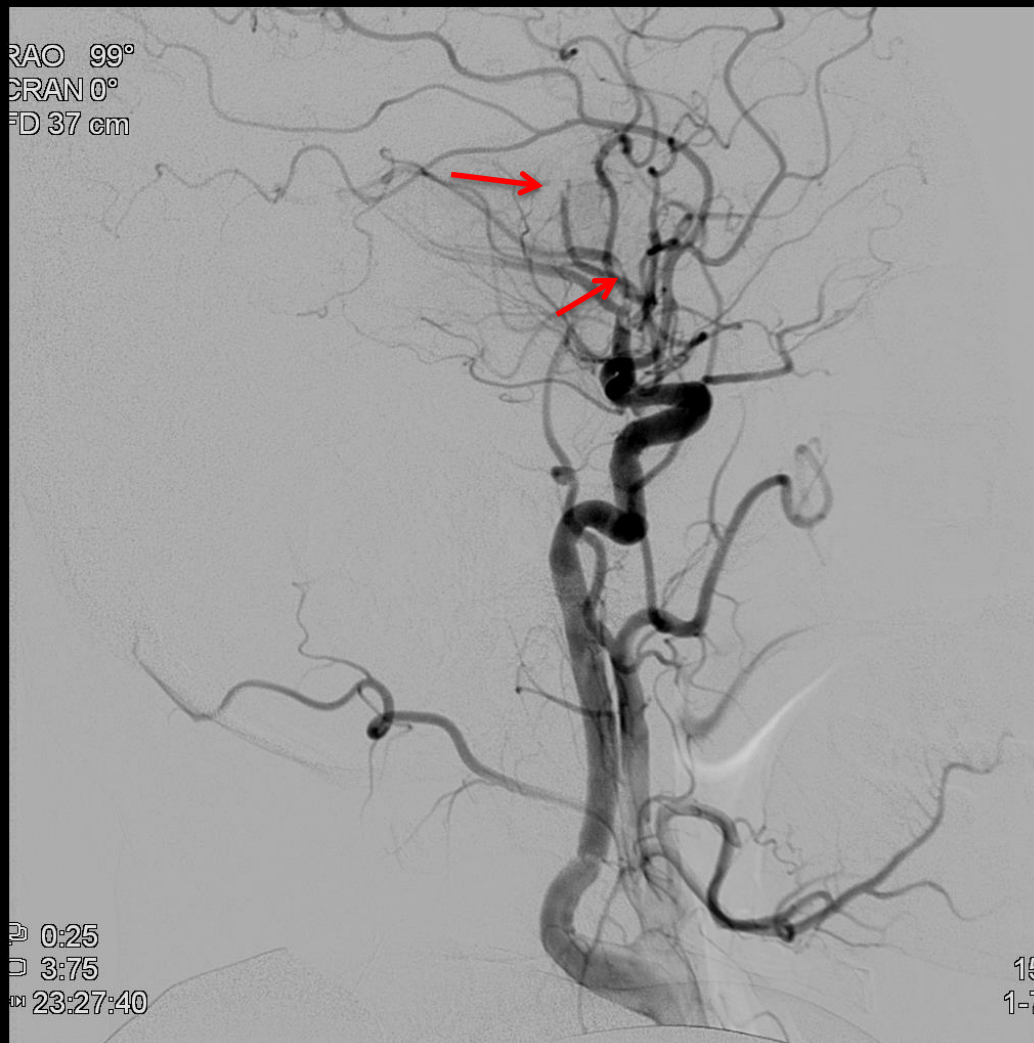

Baby Trevo (3x20) in M2-M3

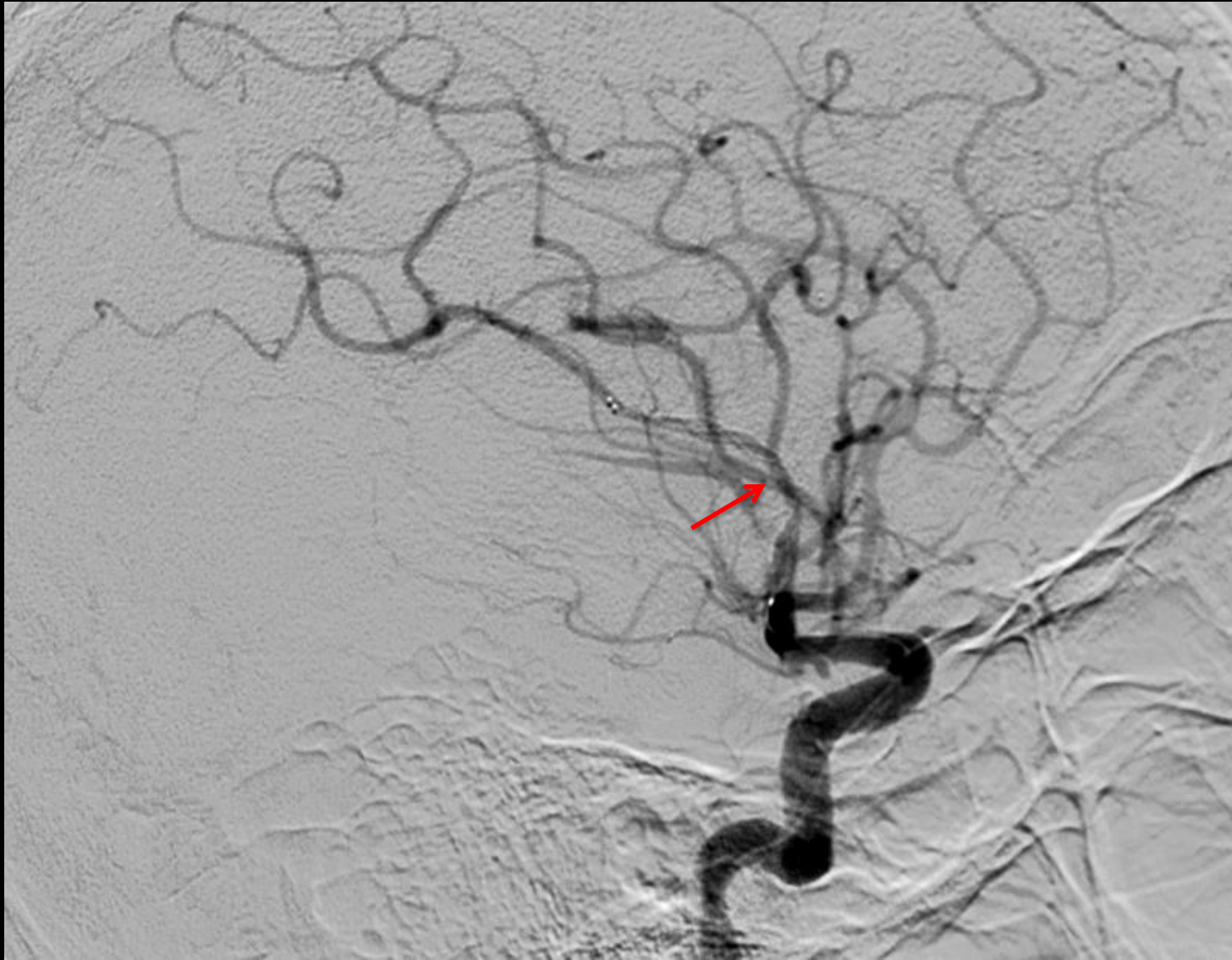

TICI 2B but Full Reperfusion of the Target Territory

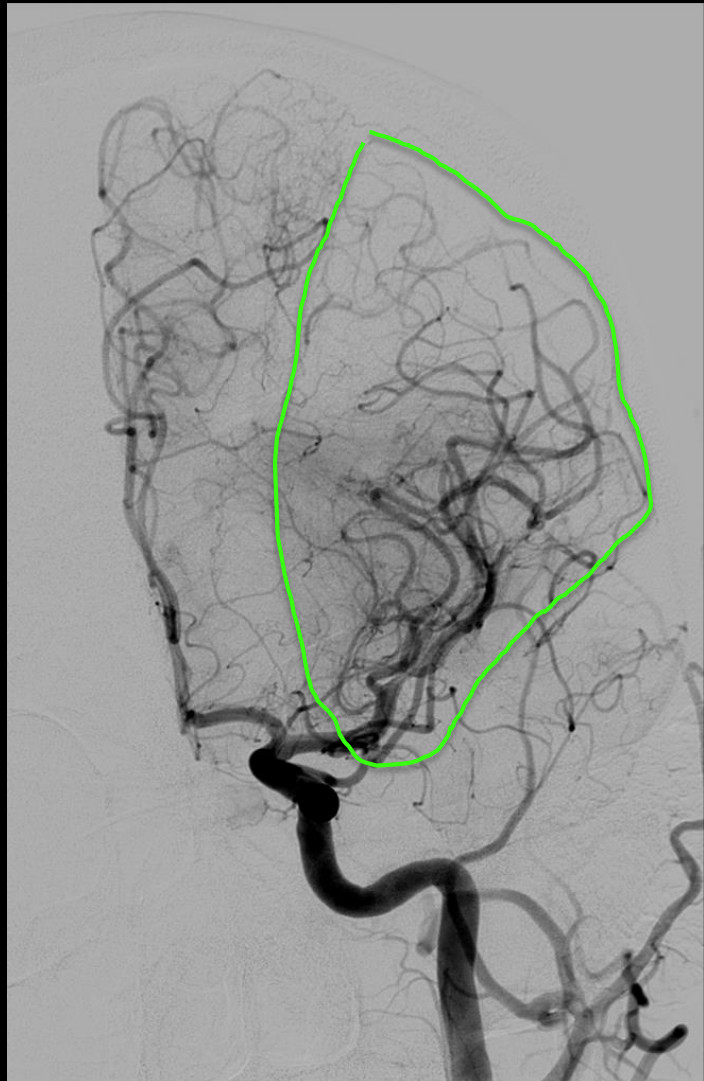

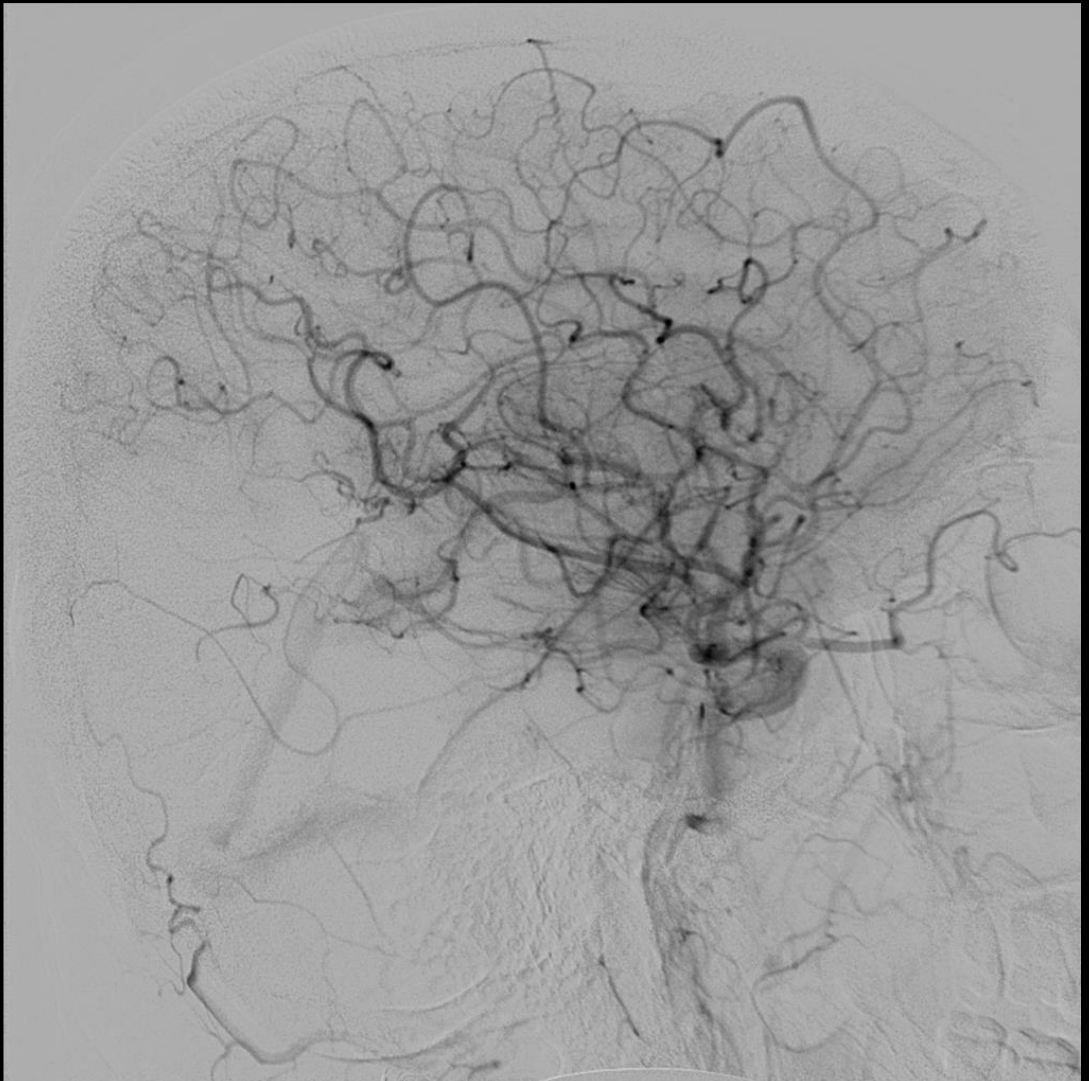

Penumbral Area Completed Spared

Pre-Treatment DWI



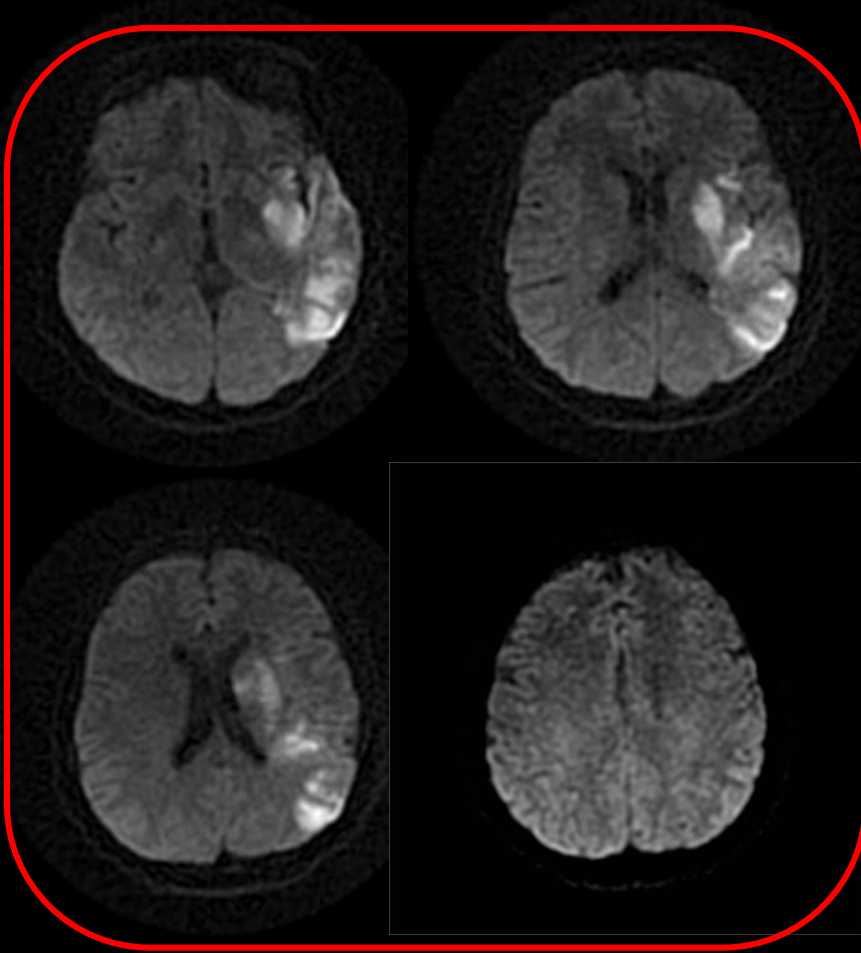

Post-Treatment DWI



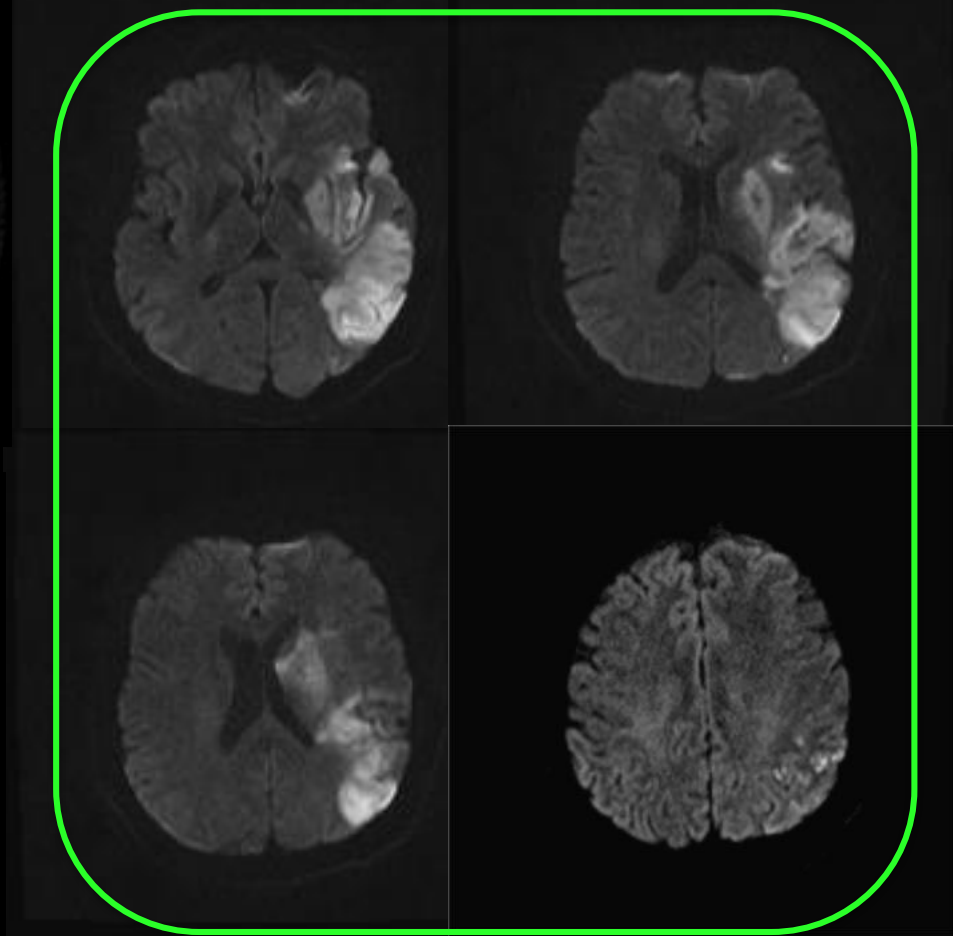

She was able to hold her baby!



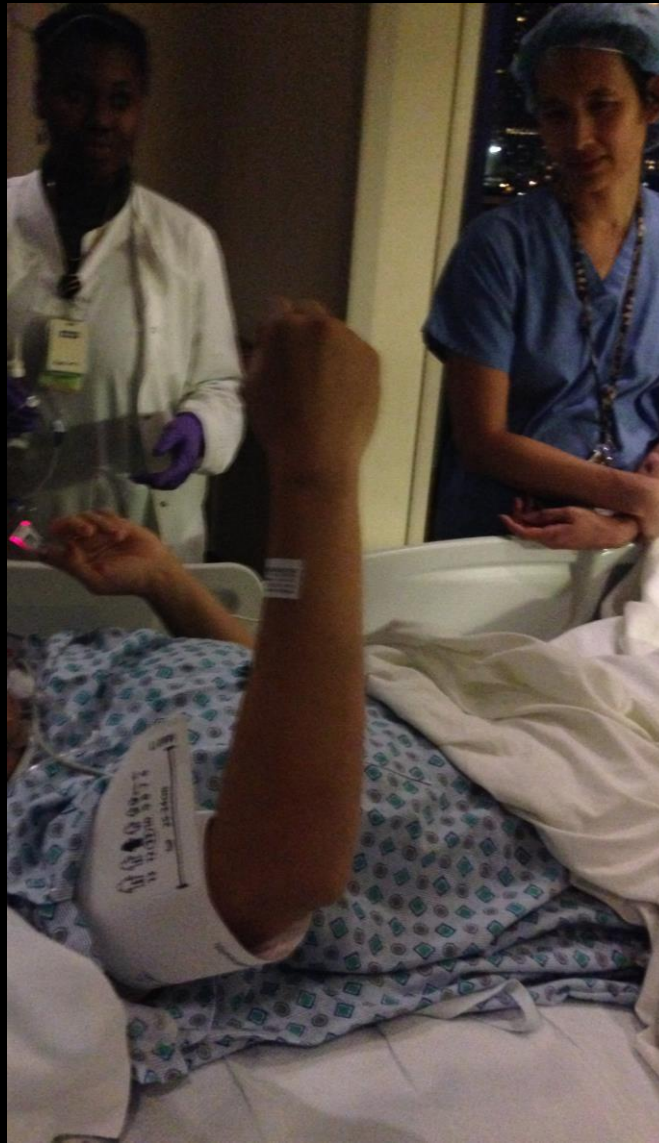

STROKE AND PREGNANCY

- US: incidence of stroke in pregnancy is increasing.
 - Nationwide Inpatient Sample
 - Between 1994–1995 to 2006–2007,
 - Rates of antenatal and postpartum hospitalizations for stroke increased by 47% and 83%, respectively.

Kuklina et al. 2011

STROKE AND PREGNANCY

- Women with concomitant diagnoses of hypertension and heart disease are more likely to also be diagnosed with a stroke of any type.
- This association was so strong, that when the authors corrected for hypertension and heart disease in a logistic regression model, the increase in stroke rates from 1994–1995 to 2006–2007 dissipated.

Kuklina et al. 2011

CONCLUSIONS

- Prenatal care / Primary Care : Critical to improve maternal outcomes
- When strokes occur (hemorrhage from aneurysm or malformation / infarct from arterial or venous disease) can be treated in comprehensive stroke centers

THANK YOU

NEUROINTERVENTION

Raul Nogueira, MD
Diogo Haussen, MD
Jonathan Grossberg, MD

Al Al-Bayati, MD
Tom Madaeil, MD
Brian Howard, MD
Anil Roy, MD

Jessica Hinton, NP
Jason Faggard, RN
Mark Prescott, RN
Duk Soon Han, RN

Sherry Sims, RT
Larry Moyer, RT
Raquel Riffas, RT
Gilbert Holland, RT

STROKE

Michael Frankel, MD
Aaron Anderson, MD
Samir Belagaje, MD
Fadi Nahab, MD
Srikant Rangaraju, MD
Nicolas Bianchi, MD
Carlos Kase, MD

Harrison Pearl, MD
Yasir Saleem, MD
Haseeb Rahman, MD
Clara Barreira, MD

NEUROSURGERY

Gustavo Pradilla, MD
Jonathan Grossberg, MD
Faiz Ahmad, MD

RESEARCH

Kiva Schindler, RN
Shannon Doppelheuer
Leah Craft
Meagan Shultz
Erin Shaad
Lori Webb, RN

Diogo.haussen@emory.edu

Cell: (786) 280-2098



**MARCUS STROKE &
NEUROSCIENCE CENTER**

